

Www.Fcpsworld.com (Institute for Fcps & Md/Ms)

www.facebook.com/FcpsWorld

www.facebook.com/GynaeObsWorld

www.facebook.com/Ophtworld

www.t.me/fcps1byfcpsworld



FILE IS ONLY FOR CLASS STUDENTS (DO NOT SHARE)



www.FCPSWORLD.com

GoldStandard FCPS (FCPS-1)

Surgery & Allied

16-June-2021 (Morning)

Recent Past Papers

www.facebook.com/fcpsworld

<https://fcpsworld.com/fcps-pastpapers>

- ✓ Clear FCPS-1 in **FIRST ATTEMPT**
- ✓ Entire course will be completed in 2 months.
- ✓ Live lectures via video Portal
- ✓ Daily Test session (Test discussion will be on Via Portal)
- ✓ Follow our complete guideline for FCPS-1
- ✓ Get Hands on 20,000 CPSP question (most of them repeat)
- ✓ Free study material, [whatsapp](#) group (only for our students)
- ✓ Don't Miss the chance. **(LIMITED SEATS AVAILABLE.)**
- ✓ WWW.FCPSWORLD.com
- ✓ WWW.facebook.com/fcpsworld
- ✓ For Details Phone# 03129684658



- ✓ Now you can join us Online for MD/MS & Fcps Preparation
- ✓ Complete course in 2months including Past paper discussion
- ✓ Join from anywhere using mobile/laptop using internet
- ✓ 100% feasible with job and 100% time adjustment for students
- ✓ www.fcpsworld.com or Contact 03129684658
- ✓ Hostel Facility is also available (for those who want to join physical classes)



FILE IS ONLY FOR CLASS STUDENTS (DO NOT SHARE)

(Errors and omissions excepted)

Cram Statements Inshallah 40 % to 60% paper will come from this file. DO not skip any file

Massive splenomegaly is seen in	Myelofibrosis
Get all papers follow our fb page www.facebook.com/fcpsworld	
Ventral spinothalamic tract carry	Itch and tickle
Temporomandibular Joint in the articular surface is stabilized by	Temporomandibular ligament
Patient presented with RTA with Tibia fracture and severe blood loss decrease GFR is due to	Decrease Arterial blood flow
The axon/structure present in nucleus of tractus solitarius is	Cell bodies of 2nd order neuron in taste pathway
Buy our book 'GoldStandard FCPS'(All papers arranged chapterwise, unitwise, topic wise, 1-liner) and revise 11yrs past papers in 7 days Order at 03129684658.	
The blood vessels that run in the kidney especially along the loop of henle	Vasa recta
Histology of slide of thick vascular wall and pseudostriated columnar epithelium points towards	Vas deference
3 layers of smooth muscles are in	Funfus of stomach
Join FcpsWorld Online Classes and Clear exam in 1st Attempt (94% Passing ratio).	
Baroreceptors respond Maximally by decreased firing frequenc in	Rapidly Decreasing BP
reduction in size of organ of a patient undergoing chemotherapy occurs due to	Direct action of chemo drug
Long thoracic got cut resulting in loss of over head abduction and winging of scapula due to	Serratus anterior
Anterior to inferior vena cava is	Righttesticular artery
beta hemolytic, catalase positive and coagulase positive organism that is	Staph. Aureus
first Premalignant change in Squamous epithelium is	Dysplasia
The hormone that acts via cGMP pathway is	ANP and NO
nerve accompanying profunda brachii artery in radial groove at shaft of humerus is	Radial nerve
most common cause of the pelvic inflammatory disease is	Chlamydia
Serous gland is	parotid
deep peronial pouch contain	Bulbourethral gland



- ✓ Now you can join us Online for MD/MS & Fcps Preparation
- ✓ Complete course in 2months including Past paper discussion
- ✓ Join from anywhere using mobile/laptop using internet
- ✓ 100% feasible with job and 100% time adjustment for students
- ✓ www.fcpsworld.com or Contact 03129684658
- ✓ Hostel Facility is also available (for those who want to join physical classes)



FILE IS ONLY FOR CLASS STUDENTS (DO NOT SHARE)

Get all papers follow our fb page www.facebook.com/fcpsworld	
Child with generalized edema and proteinurea 6g/per day. part of the kidney damaged that normally stops Albumin proteins to pass through is	Basement membrane
Buy our book 'GoldStandard FCPS'(All papers arranged chapterwise, unitwise,topic wise,1-liner) and revise 11yrs past papers in 7 days Order at 03129684658.	
Buy our book 'GoldStandard FCPS'(All papers arranged chapterwise, unitwise,topic wise,1-liner) and revise 11yrs past papers in 7 days Order at 03129684658.	
Transfuseion for factorVIII deficiency is	Cryoprecipitate
Patient was given 1litre of blood during surgery. After reeccovery in ward developed high grade fever, tachycardia, hypotension and shock. What is most likely cause?	Bacterial contaminated blood
Female had redical mastectomy which resulted in injury to thoracodorsal nerve, now she cannot scratch her back due to damage of	Latisimus dorsi
Confidence interval is calculated by	Mean & Standard error
translocation is seen in CML is	T(9:22)
A patient with injury at neck of radius lost thumb abduction and now thumb is Lateraly Rotated with reduced grip. due to damage of	Medican nerve
Thyriod gland medial relation is	Superiorthyroid artery
Dilutional hypernatremia is regulated by secretion of hormone	ANP
Site of Red/ hemorrhagic infarct is	Lung
weak neu agonist is	Tramadol
Platysma' muscle's nerve supply is	Facial nerve
Join FcpsWorld Online Classes and Clear exam in 1st Attempt (94% Passing ratio).	
most common cause of hospital acquired infection is	Staph aureus
A child, while playing football fractured neck of fibula artery damaged is	Anteriortibial artery
Get all papers follow our fb page www.facebook.com/fcpsworld	
cerebral blood flow is maximumly injcreased by	Halothane
Join FcpsWorld Online Classes and Clear exam in 1st Attempt (94% Passing ratio).	
get all papers see link https://fcpsworld.com/fcps-pastpapers	
Get all papers follow our fb page www.facebook.com/fcpsworld	
Pulmonary vasoconstruction occurs due to:	Reduced systemic



- ✓ Now you can join us Online for MD/MS & Fcps Preparation
- ✓ Complete course in 2months including Past paper discussion
- ✓ Join from anywhere using mobile/laptop using internet
- ✓ 100% feasible with job and 100% time adjustment for students
- ✓ www.fcpsworld.com or Contact 03129684658
- ✓ Hostel Facility is also available (for those who want to join physical classes)



FILE IS ONLY FOR CLASS STUDENTS (DO NOT SHARE)

	PO2
Join FcpsWorld Online Classes and Clear exam in 1st Attempt (94% Passing ratio).	
Female hand cut with knife, doesn't heal properly since last two weeks, presented with fever, Hb 8gm/dl, RBS 120 mg/dl due to	Infection
Buy our book 'GoldStandard FCPS'(All papers arranged chapterwise, unitwise, topic wise, 1-liner) and revise 11yrs past papers in 7 days Order at 03129684658.	
RT hypoglossal nerve damage will cause	Tongue deviated on RT side with Atrophy
get all papers see link https://fcpsworld.com/fcps-pastpapers	
Get all papers follow our fb page www.facebook.com/fcpsworld	
Join FcpsWorld Online Classes and Clear exam in 1st Attempt (94% Passing ratio).	
The extra systolic beat produces	Decrease pulse pressure because SV is decreased
Pulsation of the femoral artery is felt at	Mid inguinal point
Neisseria meningitidis releases	Endotoxin
Buy our book 'GoldStandard FCPS'(All papers arranged chapterwise, unitwise, topic wise, 1-liner) and revise 11yrs past papers in 7 days Order at 03129684658.	
artery remain in true pelvis is	Middle rectal artery
Most potent antioxidant is	Glutathione
patient with consolidation in right lung apex, he died and autopsy shows enlarged liver and hepatocytes filled with lipids, cause of death is	Chronic alcoholism
Inj Penicillin given to a boy went wrong and boy developed Hypotension, Bradycardia, Rash, Difficulty to breathe. Counteracted via	I/M Epinephrine
Join FcpsWorld Online Classes and Clear exam in 1st Attempt (94% Passing ratio).	
Patient with weakness in Right upper and Right lower limb and angle of mouth deviate to Left while talking he also has ophthalmopathy. Lesion site is	Internal Capsule
Get all papers follow our fb page www.facebook.com/fcpsworld	
get all papers see link https://fcpsworld.com/fcps-pastpapers	
Join FcpsWorld Online Classes and Clear exam in 1st Attempt (94% Passing ratio).	
lipid mobilizing drug causing decrease plasma triglyceride levels & increase plasma HDL is	Gemfibrozil
decreases in neuronal excitability by change in resting membrane potential occur via	Hypokgtemia
Most commonly used route for emergency pericardiocentesis in cardiac	Subxiphoid



- ✓ Now you can join us Online for MD/MS & Fcps Preparation
- ✓ Complete course in 2months including Past paper discussion
- ✓ Join from anywhere using mobile/laptop using internet
- ✓ 100% feasible with job and 100% time adjustment for students
- ✓ www.fcpsworld.com or Contact 03129684658
- ✓ Hostel Facility is also available (for those who want to join physical classes)



FILE IS ONLY FOR CLASS STUDENTS (DO NOT SHARE)

tamponade is	
distended abdomen H/o blood transfusions Crew Cut appearance of the skull with MCV 51, MCH 17 and low Hb. Confirmatory test is	Hb electrophoresis
A patient presented with Microcytic Hypochromic Anemia ana Eosinophilia. Microscopy shows Parasite eggs are of	Ancylostoma duodenale
45X0 is karyotype of	Turner syndrome
Unique property Of cardiac muscles is	70% O ₂ consumption at rest
get all papers see link https://fcpsworld.com/fcps-pastpapers	
Buy our book 'GoldStandard FCPS'(All papers arranged chapterwise, unitwise,topic wise,1-liner) and revise 11yrs past papers in 7 days Order at 03129684658.	
S1 is louder in	The mitral stenosis
Atypcal lymphocytosis in infectiou&mono nucleosis is due to	EBV
Join FcpsWorld Online Classes and Clear exam in 1st Attempt (94% Passing ratio).	
Buy our book 'GoldStandard FCPS'(All papers arranged chapterwise, unitwise,topic wise,1-liner) and revise 11yrs past papers in 7 days Order at 03129684658.	
Buy our book 'GoldStandard FCPS'(All papers arranged chapterwise, unitwise,topic wise,1-liner) and revise 11yrs past papers in 7 days Order at 03129684658.	
Join FcpsWorld Online Classes and Clear exam in 1st Attempt (94% Passing ratio).	
Buy our book 'GoldStandard FCPS'(All papers arranged chapterwise, unitwise,topic wise,1-liner) and revise 11yrs past papers in 7 days Order at 03129684658.	
Renin is increased by	Decreased potassium
get all papers see link https://fcpsworld.com/fcps-pastpapers	
A patient presented with dysphagia to liquids barium studies and endoscopy revealed No mechanical obstruction. diagnosis is	Neuromuscular incoordination
get all papers see link https://fcpsworld.com/fcps-pastpapers	
Buy our book 'GoldStandard FCPS'(All papers arranged chapterwise, unitwise,topic wise,1-liner) and revise 11yrs past papers in 7 days Order at 03129684658.	
high white cell count in an acute viral infection, is marked by an increased number of	Lymphocytes
Autoimmune Hemolysis due to Rh incompatibility is hypersensitivity reaction of	Type 2- Complement Mediated
Buy our book 'GoldStandard FCPS'(All papers arranged chapterwise, unitwise,topic wise,1-liner) and	



- ✓ Now you can join us Online for MD/MS & Fcps Preparation
- ✓ Complete course in 2months including Past paper discussion
- ✓ Join from anywhere using mobile/laptop using internet
- ✓ 100% feasible with job and 100% time adjustment for students
- ✓ www.fcpsworld.com or Contact 03129684658
- ✓ Hostel Facility is also available (for those who want to join physical classes)



FILE IS ONLY FOR CLASS STUDENTS (DO NOT SHARE)

revise 11yrs past papers in 7 days Order at 03129684658.	
Get all papers follow our fb page www.facebook.com/fcpsworld	
Diabetic 50 yrs old Patient having Vertical diplopia and unable to read .Nerve arising from left side of dorsal brainstem is damages which is	Trochlear nerve
PTH action occurs	Increase calcium resorption from bones
The Beriberi is caused by deficiency of	Thiamine
patient with RTA eight hours back, blood at the External Urethral Meatus, not passed urine and bladder is palpable per abdomen due to	Urethral injury
Traveler's diarrhea. Treatment is	Diphenoxylate
Get all papers follow our fb page www.facebook.com/fcpsworld	
Buy our book 'GoldStandard FCPS'(All papers arranged chapterwise, unitwise,topic wise,1-liner) and revise 11yrs past papers in 7 days Order at 03129684658.	
Get all papers follow our fb page www.facebook.com/fcpsworld	
Cystic hygroma is found in	Turner syndrome
Join FcpsWorld Online Classes and Clear exam in 1st Attempt (94% Passing ratio).	
Faster spread of impulse in cardiac muscles and Heart works as syncytium because of	Gap junctions
Get all papers follow our fb page www.facebook.com/fcpsworld	
Abdominal angina is due to occlusion of	Superior Mesenteric Artery
PENICILLIN works on Gram Positive bacteria through	Inhibition of cell wall synthesis
The reticuloendothelial system is affected by	Histoplasmosis
If on 12th post operative wound greenish pus is discharging the causative organism is	Pseudomonas
Right side weakness for 2 days with diplopia while looking left is Lesion of	Midbrain
Join FcpsWorld Online Classes and Clear exam in 1st Attempt (94% Passing ratio).	
A CCF patient in emergency presented ' LVF AND SOB, treatment of choice is	I.V frusemide
HQNnone which stimulates Mlease of HCO₃ from Pancreas without stimulating pancreatic enzyme secretions is	Secretin
Example of Type 3 Hypersensitivity Reaction is	Post streptococcal Glomerulonephritis
Blood supply of rectum is	Branches of inferior



- ✓ Now you can join us Online for MD/MS & Fcps Preparation
- ✓ Complete course in 2months including Past paper discussion
- ✓ Join from anywhere using mobile/laptop using internet
- ✓ 100% feasible with job and 100% time adjustment for students
- ✓ www.fcpsworld.com or Contact 03129684658
- ✓ Hostel Facility is also available (for those who want to join physical classes)

Www.Fcpsworld.com (Institute for Fcps & Md/Ms)

www.facebook.com/FcpsWorld

www.facebook.com/GynaeObsWorld

www.facebook.com/Ophtworld

www.t.me/fcps1byfcpsworld



FILE IS ONLY FOR CLASS STUDENTS (DO NOT SHARE)

	mesenteric artery
Buy our book 'GoldStandard FCPS'(All papers arranged chapterwise, unitwise,topic wise,1-liner) and revise 11yrs past papers in 7 days Order at 03129684658.	
drug given preoperatively to a patient with liver decompensation is	Lorazepam
Patient with weakness, constipation, Palpitations & sinking heart. His ECG shows narrow depressed T wave and prolonged PR interval the reason is	Hypokolemia
Get all papers follow our fb page www.facebook.com/fcpsworld	
get all papers see link https://fcpsworld.com/fcps-pastpapers	
Diabetic patient with abscess on angle of mouth discharging sinus Histology shows granuloma most likely involved Organism is	Actinomycetes
get all papers see link https://fcpsworld.com/fcps-pastpapers	
muscle of the quiet inspiration is	Diaphragm
get all papers see link https://fcpsworld.com/fcps-pastpapers	
drug excrete without any bioformation and contraindicated in pregnancy is	Streptomycin



- ✓ Now you can join us Online for MD/MS & Fcps Preparation
- ✓ Complete course in 2 months including Past paper discussion
- ✓ Join from anywhere using mobile/laptop using internet
- ✓ 100% feasible with job and 100% time adjustment for students
- ✓ www.fcpsworld.com or Contact 03129684658
- ✓ Hostel Facility is also available (for those who want to join physical classes)

Www.Fcpsworld.com (Institute for Fcps & Md/Ms)

www.facebook.com/FcpsWorld

www.facebook.com/GynaeObsWorld

www.facebook.com/Ophtworld

www.t.me/fcps1byfcpsworld



FILE IS ONLY FOR CLASS STUDENTS (DO NOT SHARE)

[Join FcpsWorld Telegram group](#)

www.t.me/fcps1byfcpsworld

AND

❖ Whatsapp 03129684658 to join whatsapp group of your specialty

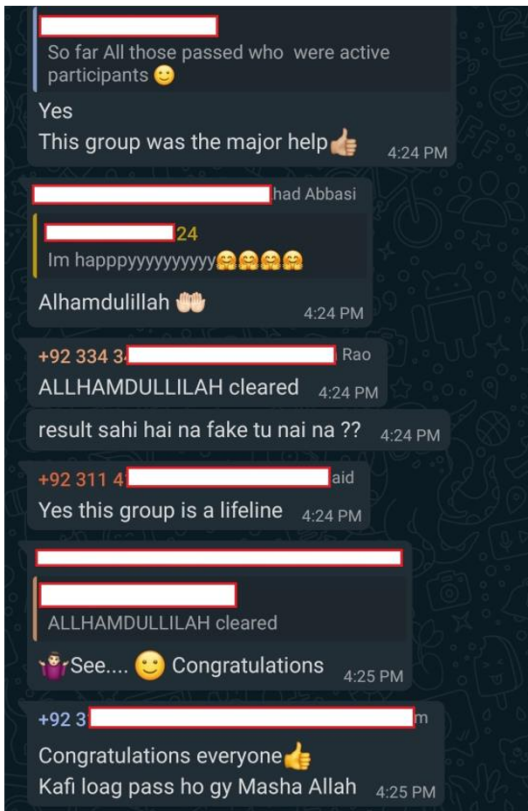

any More Success



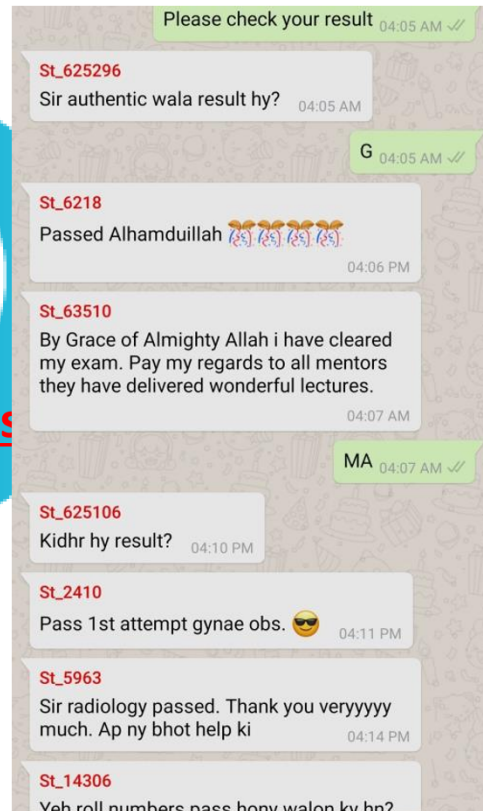

- ✓ Now you can join us Online for MD/MS & Fcps Preparation
- ✓ Complete course in 2months including Past paper discussion
- ✓ Join from anywhere using mobile/laptop using internet
- ✓ 100% feasible with job and 100% time adjustment for students
- ✓ www.fcpsworld.com or Contact 03129684658
- ✓ Hostel Facility is also available (for those who want to join physical classes)

FILE IS ONLY FOR CLASS STUDENTS (DO NOT SHARE)



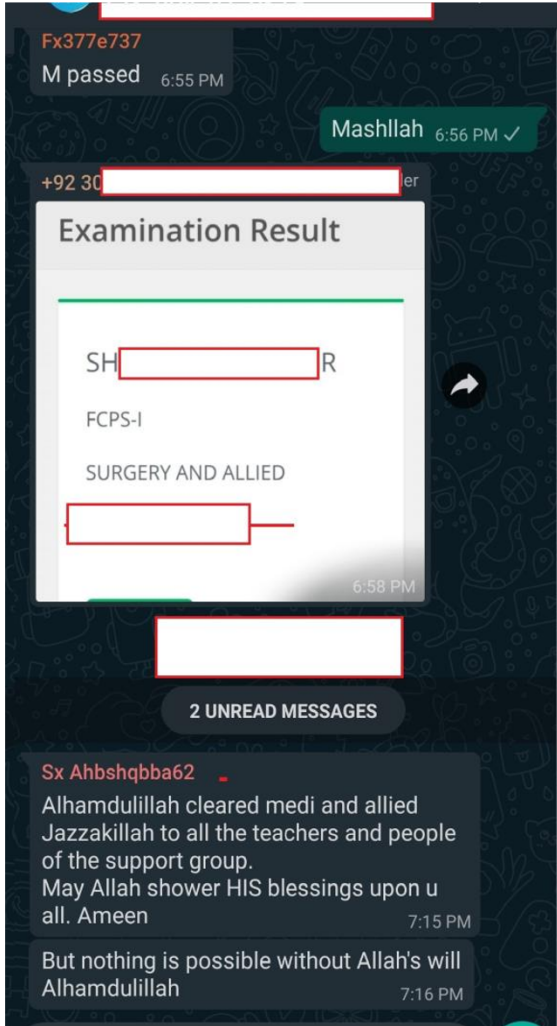

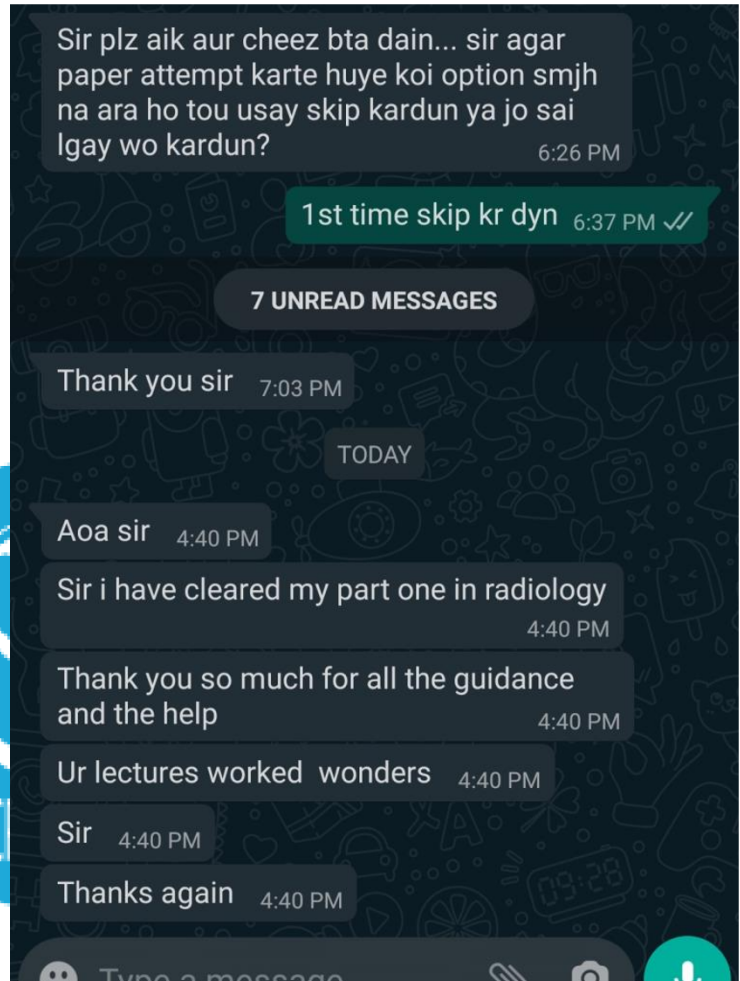

& Many More Success Stories



- ✓ Now you can join us Online for MD/MS & Fcps Preparation
- ✓ Complete course in 2months including Past paper discussion
- ✓ Join from anywhere using mobile/laptop using internet
- ✓ 100% feasible with job and 100% time adjustment for students
- ✓ www.fcpsworld.com or Contact 03129684658
- ✓ Hostel Facility is also available (for those who want to join physical classes)

Www.Fcpsworld.com (Institute for Fcps & Md/Ms)

www.facebook.com/FcpsWorld

www.facebook.com/GynaeObsWorld

www.facebook.com/Ophtworld

www.t.me/fcps1byfcpsworld



FILE IS ONLY FOR CLASS STUDENTS (DO NOT SHARE)

FCPS-1 ONLINE COURSE

Join FcpsWorld Online preparation courses and clear exam in 1st Attempt.

WWW.FCPSWORLD.COM



Fcpsworld



www.fcpsworld.com



- ✓ Now you can join us Online for MD/MS & Fcps Preparation
- ✓ Complete course in 2months including Past paper discussion
- ✓ Join from anywhere using mobile/laptop using internet
- ✓ 100% feasible with job and 100% time adjustment for students
- ✓ www.fcpsworld.com or Contact 03129684658
- ✓ Hostel Facility is also available (for those who want to join physical classes)

Www.Fcpsworld.com (Institute for Fcps & Md/Ms)

www.facebook.com/FcpsWorld

www.facebook.com/GynaeObsWorld

www.facebook.com/Ophtworld

www.t.me/fcps1byfcpsworld



FILE IS ONLY FOR CLASS STUDENTS (DO NOT SHARE)



- ✓ Now you can join us Online for MD/MS & Fcps Preparation
- ✓ Complete course in 2 months including Past paper discussion
- ✓ Join from anywhere using mobile/laptop using internet
- ✓ 100% feasible with job and 100% time adjustment for students
- ✓ www.fcpsworld.com or Contact 03129684658
- ✓ Hostel Facility is also available (for those who want to join physical classes)

Www.Fcpsworld.com (Institute for Fcps & Md/Ms)

www.facebook.com/FcpsWorld

www.facebook.com/GynaeObsWorld

www.facebook.com/Ophtworld

www.t.me/fcps1byfcpsworld



FILE IS ONLY FOR CLASS STUDENTS (DO NOT SHARE)

GoldStandard FCPS

- ✓ Feb 2021 papers (recent updated)
- ✓ Authentic most repeated papers.
- ✓ MCQs with explanation and reference.
- ✓ 1 liner for rapid revision. (Cram them)
- ✓ Clear FCPS-1 in 1st Attempt (Dont miss chance)
- ✓ Free Cash on Delivery Order at 03129684658



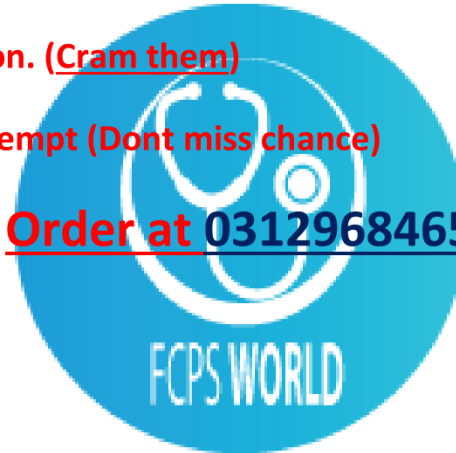

- ✓ Now you can join us Online for MD/MS & Fcps Preparation
- ✓ Complete course in 2months including Past paper discussion
- ✓ Join from anywhere using mobile/laptop using internet
- ✓ 100% feasible with job and 100% time adjustment for students
- ✓ www.fcpsworld.com or Contact 03129684658
- ✓ Hostel Facility is also available (for those who want to join physical classes)