

www.facebook.com/FcpsWorld
www.facebook.com/GynaeObsWorld
www.facebook.com/Ophtworld
www.t.me/fcps1byfcpsworld

FILE IS ONLY FOR CLASS STUDENTS (DO NOT SHARE)



GoldStandard FCPS (FCPS-1)

Medicine & Allied

17-June-2021 (Morning)

Recent Past Papers

www.FcpsWorld.com

- ✓ Clear FCPS-1 in FIRST ATTEMPT
- Entire course will be completed in 2 months.
- ✓ Live lectures via video Portal
- ✓ Daily Test session (Test discussion will be on Via Portal)
- ✓ Follow our complete guideline for FCPS-1
- ✓ Get Hands on 20,000 CPSP question (most of them repeat)
- ✓ Free study material, whatsapp group (only for our students)
- ✓ Don't Miss the chance. (LIMITED SEATS AVAILABLE.)
- ✓ WWW.FCPSWORLD.com
- ✓ WWW.facebook.com/fcpsworld
- √ For Details Phone# 03129684658



- ✓ Now you can join us Online for MD/MS & Fcps Preparation
- ✓ Complete course in 2months including Past paper discussion
- ✓ Join from anywhere using mobile/laptop using internet
- ✓ 100% feasible with job and 100% time adjustment for students
- √ www.fcpsworld.com or Contact 03129684658
- ✓ Hostel Facility is also available (for those who want to join physical classes)



www.facebook.com/FcpsWorld www.facebook.com/GynaeObsWorld www.facebook.com/Ophtworld www.t.me/fcps1byfcpsworld

FILE IS ONLY FOR CLASS STUDENTS (DO NOT SHARE)

(Errors and omissions excepted)

Cram Statements Inshllah 40 % to 60% paper will come from this file. DO not skip any file

Drug of choice for vesicles on lips is	Acyclovir
After BMT, pt presents with scaly rash on arm increase in Hb and	graft Vs host rejection
platelets, this ocurs due to	
Appendix is supplied by appendicular artery ,a branch of	lleoccolic
A decrease in insulin cause	Ketogenesis in liver
Neurotransmitter of outflow of basal ganglia is	GABA
Starvation results in	Ketone bodies formation
19 yr boy sitting in a well ventilated room. profusely sweating with	Mental Stress
pulse 120beats/min BD 150/90.would have	
small cell (oat cell) lung carcinoma turner marker is	ACTH
Most Reliable indicator & Monitor of Recent of hepatitis B- infection	HBsAg
neck rigidity .CSF protein 200mg/dl. Glucose 30 mg/dl. WBCs Raised	TBM
with 200 lymphocytes. Dx	
Buy our book 'GoldStandard FCPS'(All papers arranged chapterwise, unitwis	se,topic wise,1-liner) and
revise 11yrs past papers in 7 days Order at 03129684658.	NAT 2000 1000 1000
The respiratory droplet can transmit in a maximum distance of	1-2ft
A child has presented with dark colored urine and clay colored stool, the	Obstructive jaundice
cause is	
6 months after transplant sign symptoms of renal failure which	Acute cellular rejection
improved on immunosuppressive. Due to	
Buy our book 'GoldStandard FCPS'(All papers arranged chapterwise, unitwise,topic wise,1-liner) and	
revise 11yrs past papers in 7 days Order at 03129684658.	
vaccine given to the patient undergone splenectomy is	Pneumococcal
Pulmonary vascular resistance decreases in	Moderate exercise
Join FcpsWorld Online Classes and Clear exam in 1st Attempt (94% Passing ratio). www.fcpsworld.com	
Lidocaine MOA as antiarrhythmic is	decrease action potential
The Diffusing Lung capacity is maximum in	polycythemia
Join FcpsWorld Online Classes and Clear exam in 1st Attempt (94% Passing ratio). www.fcpsworld.com	
Activation of pancreatic enzymes is by	Enterokinase
Distribution of values in a given data is	Frequency
Basophilia and stains blue due to	RER



- ✓ Now you can join us Online for MD/MS & Fcps Preparation
- ✓ Complete course in 2months including Past paper discussion
- ✓ Join from anywhere using mobile/laptop using internet
- ✓ 100% feasible with job and 100% time adjustment for students
- ✓ www.fcpsworld.com or Contact 03129684658
- ✓ Hostel Facility is also available (for those who want to join physical classes)





Buy our book 'GoldStandard FCPS'(All papers arranged chapterwise, unitwise, topic wise,1-liner) and revise 11yrs past papers in 7 days Order at 03129684658. CNS tumor due to radiation is Factory worker with motor disfunction, depression, tremors, and Body pains. Labs showed Microcytic, hypochromic anemia, cause is Join FcpsWorld Online Classes and Clear exam in 1st Attempt (94% Passing ratio). www.fcpsworld.com Buy our book 'GoldStandard FCPS'(All papers arranged chapterwise, unitwise, topic wise,1-liner) and revise 11yrs past papers in 7 days Order at 03129684658. Restrictive lung disease like Pulmonary fibrosis has normal FEV1/FVC A young farmer while working in field became unconscious . He will also have Join FcpsWorld Online Classes and Clear exam in 1st Attempt (94% Passing ratio). www.fcpsworld.com VC < 80% is Restrictive lung disease Posterior interventrivir arter, is the branch of RGA Join FcpsWorld Online Classes and Clear exam in 1st Attempt (94% Passing ratio). www.fcpsworld.com Buy our book 'GoldStandard FCPS'(All papers arranged chapterwise, unitwise, topic wise,1-liner) and revise 11yrs past papers in 7 days Order at 03129684658. Second part of duodenum is crossed anteriorly by Transverse mesocolon pain and dryness of eyes, dry mouth and parotid swelling, dysphagia and pneumonitis, feco-oral transmission occur in viruses of Hep E,A The optic chlasma lesion causes Diagnostic investigation of mystheBia Gravis is Anti ach antibodt test undergoing an axillary node clearance for breast cancer encountered during the axillary dissection? Cerebellum connected to midbrain via Chronic hpertension Edema is due to Increase hydrostatic pressure Buy our book 'GoldStandard FCPS'(All papers arranged chapterwise, unitwise, topic wise,1-liner) and revise 11yrs past papers in 7 days Order at 03129684658. Join FcpsWorld Online Classes and Clear exam in 1st Attempt (94% Passing ratio). www.fcpsworld.com	Join FcpsWorld Online Classes and Clear exam in 1st Attempt (94% Passing ratio). www.fcpsworld.com	
CNS tumor due to radiation is Factory worker with motor disfunction, depression, tremors, and Body pains. Labs showed Microcytic, hypochromic anemia, cause is Join FcpsWorld Online Classes and Clear exam in 1st Attempt (94% Passing ratio). www.fcpsworld.com Buy our book 'GoldStandard FCPS' (All papers arranged chapterwise, unitwise, topic wise,1-liner) and revise 11yrs past papers in 7 days Order at 03129684658. Restrictive lung disease like Pulmonary fibrosis has normal FEV1/FVC A young farmer while working in field became unconscious . He will also have Join FcpsWorld Online Classes and Clear exam in 1st Attempt (94% Passing ratio). www.fcpsworld.com VC < 80% is Restrictive lung disease Posterior interventrivlr arter, is the branch of RGA Join FcpsWorld Online Classes and Clear exam in 1st Attempt (94% Passing ratio). www.fcpsworld.com Buy our book 'GoldStandard FCPS' (All papers arranged chapterwise, unitwise, topic wise,1-liner) and revise 11yrs past papers in 7 days Order at 03129684658. Second part of duodenum is crossed anteriorly by Transverse mesocolon pain and dryness of eyes, dry mouth and parotid swelling, dysphagia and pneumonitis, feco-oral transmission occur in viruses of Hep E,A The optic chlasma lesion causes Bitemporal hemianopia Diagnostic investigation of mystheBia Gravis is Anti ach antibodt test undergoing an axillary node clearance for breast cancer encountered during the axillary dissection? Cerebellum connected to midbrain via Sup. cerebral peduncles Chronic hpertension Edema is due to Increase hydrostatic pressure Buy our book 'GoldStandard FCPS' (All papers arranged chapterwise, unitwise, topic wise, 1-liner) and revise 11yrs past papers in 7 days Order at 03129684658. Join FcpsWorld Online Classes and Clear exam in 1st Attempt (94% Passing ratio). www.fcpsworld.com Fetal period starts after	Buy our book 'GoldStandard FCPS'(All papers arranged chapterwise, unitwise,topic wise,1-liner) and	
Factory worker with motor disfunction, depression, tremors, and Body pains. Labs showed Microcytic, hypochromic anemia, cause is Join FcpsWorld Online Classes and Clear exam in 1st Attempt (94% Passing ratio). www.fcpsworld.com Buy our book 'GoldStandard FCPS' (All papers arranged chapterwise, unitwist, topic wise,1-liner) and revise 11yrs past papers in 7 days Order at 03129684658. Restrictive lung disease like Pulmonary fibrosis has normal FEV1/FVC A young farmer while working in field became unconscious. He will also have Join FcpsWorld Online Classes and Clear exam in 1st Attempt (94% Passing ratio). www.fcpsworld.com VC < 80% is Restrictive lung disease Posterior interventrivir arter, is the branch of RGA Join FcpsWorld Online Classes and Clear exam in 1st Attempt (94% Passing ratio). www.fcpsworld.com Buy our book 'GoldStandard FCPS' (All papers arranged chapterwise, unitwist, topic wise,1-liner) and revise 11yrs past papers in 7 days Order at 03129684558. Second part of duodenum is crossed anteriorly by Transverse mesocolon sigogren syndrome and pneumonitis, feco-oral transmission occur in viruses of Hep E,A The optic chlasma lesion causes Bitemporal hemianopia Diagnostic investigation of mystheBia Gravis is Anti ach antibodt test undergoing an axillary node clearance for breast cancer encountered during the axillary dissection? Cerebellum connected to midbrain via Sup. cerebral peduncles Chronic hpertension Edema is due to Increase hydrostatic pressure Buy our book 'GoldStandard FCPS' (All papers arranged chapterwise, unitwist, topic wise,1-liner) and revise 11yrs past papers in 7 days Order at 03129684658. Join FcpsWorld Online Classes and Clear exam in 1st Attempt (94% Passing ratio). www.fcpsworld.com Fetal period starts after	revise 11yrs past papers in 7 days Order at 03129684658.	
pains. Labs showed Microcytic, hypochromic anemia, cause is Join FcpsWorld Online Classes and Clear exam in 1st Attempt (94% Passing ratio). www.fcpsworld.com Buy our book 'GoldStandard FCPS'(All papers arranged chapterwise, unitwise, topic wise, 1-liner) and revise 11yrs past papers in 7 days Order at 03129684658. Restrictive lung disease like Pulmonary fibrosis has normal Ayoung farmer while working in field became unconscious . He will also have Join FcpsWorld Online Classes and Clear exam in 1st Attempt (94% Passing ratio). www.fcpsworld.com VC < 80% is Restrictive lung disease Posterior interventrivlr arter, is the branch of RGA Join FcpsWorld Online Classes and Clear exam in 1st Attempt (94% Passing ratio). www.fcpsworld.com Buy our book 'GoldStandard FCPS' (All papers arranged chapterwise, unitwise, topic wise, 1-liner) and revise 11yrs past papers in 7 days Order at 03129684658. Second part of duodenum is crossed anteriorly by Transverse mesocolon pain and dryness of eyes, dry mouth and parotid swelling, dysphagia and pneumonitis, feco-oral transmission occur in viruses of Hep E,A The optic chlasma lesion causes Bitemporal hemianopia Diagnostic investigation of mystheBia Gravis is undergoing an axillary node clearance for breast cancer encountered during the axillary dissection? Cerebellum connected to midbrain via Sup. cerebral peduncles Chronic hpertension Edema is due to Increase hydrostatic pressure Buy our book 'GoldStandard FCPS' (All papers arranged chapterwise, unitwise, topic wise, 1-liner) and revise 11yrs past papers in 7 days Order at 03129684658. Join FcpsWorld Online Classes and Clear exam in 1st Attempt (94% Passing ratio). www.fcpsworld.com Fetal period starts after	CNS tumor due to radiation is	Meningioma
Join FcpsWorld Online Classes and Clear exam in 1st Attempt (94% Passing ratio). www.fcpsworld.com Buy our book 'GoldStandard FCPS' (All papers arranged chapterwise, unitwise,topic wise,1-liner) and revise 11yrs past papers in 7 days Order at 03129684658. Restrictive lung disease like Pulmonary fibrosis has normal FEV1/FVC A young farmer while working in field became unconscious . He will also have Join FcpsWorld Online Classes and Clear exam in 1st Attempt (94% Passing ratio). www.fcpsworld.com VC < 80% is Restrictive lung disease Posterior interventrivlr arter, is the branch of RGA Join FcpsWorld Online Classes and Clear exam in 1st Attempt (94% Passing ratio). www.fcpsworld.com Buy our book 'GoldStandard FCPS' (All papers arranged chapterwise, unitwise,topic wise,1-liner) and revise 11yrs past papers in 7 days Order at 03129684558. Second part of duodenum is crossed anteriorly by Transverse mesocolon pain and dryness of eyes, dry mouth and parotid swelling, dysphagia and pneumonitis, feco-oral transmission occur in viruses of Hep E,A The optic chlasma lesion causes Bitemporal hemianopia Diagnostic investigation of mystheBia Gravis is Anti ach antibodt test undergoing an axillary node clearance for breast cancer encountered during the axillary dissection? Cerebellum connected to midbrain via Sup. cerebral peduncles Chronic hpertension Edema is due to Increase hydrostatic pressure Buy our book 'GoldStandard FCPS' (All papers arranged chapterwise, unitwise,topic wise,1-liner) and revise 11yrs past papers in 7 days Order at 03129684658. Join FcpsWorld Online Classes and Clear exam in 1st Attempt (94% Passing ratio). www.fcpsworld.com Fetal period starts after	Factory worker with motor disfunction, depression, tremors, and Body	Lead poisoning
Buy our book 'GoldStandard FCPS' (All papers arranged chapterwise, unitwise, topic wise, 1-liner) and revise 11yrs past papers in 7 days Order at 03129684658. Restrictive lung disease like Pulmonary fibrosis has normal FEV1/FVC A young farmer while working in field became unconscious . He will also have Bilateral pinpoint pupil Bilateral pinpoint pupil Bilateral pinpoint pupil have NC < 80% is Restrictive lung disease Posterior interventrivlr arter, is the branch of RGA Join FcpsWorld Online Classes and Clear exam in 1st Attempt (94% Passing ratio). www.fcpsworld.com Buy our book 'GoldStandard FCPS' (All papers arranged chapterwise, unitwise, topic wise, 1-liner) and revise 11yrs past papers in 7 days Order at 03129684658. Second part of duodenum is crossed anteriorly by Transverse mesocolon pain and dryness of eyes, dry mouth and parotid swelling, dysphagia and pneumonitis, feco-oral transmission occur in viruses of Hep E,A The optic chlasma lesion causes Bitemporal hemianopia Diagnostic investigation of mystheBia Gravis is Anti ach antibodt test undergoing an axillary node clearance for breast cancer encountered during the axillary dissection? Cerebellum connected to midbrain via Sup. cerebral peduncles Chronic hpertension Edema is due to Increase hydrostatic pressure Buy our book 'GoldStandard FCPS' (All papers arranged chapterwise, unitwise, topic wise, 1-liner) and revise 11yrs past papers in 7 days Order at 03129684658. Join FcpsWorld Online Classes and Clear exam in 1st Attempt (94% Passing ratio). www.fcpsworld.com Fetal period starts after		
Restrictive lung disease like Pulmonary fibrosis has normal FEV1/FVC A young farmer while working in field became unconscious . He will also have Join FcpsWorld Online Classes and Clear exam in 1st Attempt (94% Passing ratio). www.fcpsworld.com VC < 80% is Restrictive lung disease Posterior interventrivlr arter, is the branch of RGA Join FcpsWorld Online Classes and Clear exam in 1st Attempt (94% Passing ratio). www.fcpsworld.com Buy our book 'GoldStandard FCPS'(All papers arranged chapterwise, unitwise, topic wise, 1-liner) and revise 11yrs past papers in 7 days Order at 03129684658. Second part of duodenum is crossed anteriorly by Transverse mesocolon pain and dryness of eyes, dry mouth and parotid swelling, dysphagia and pneumonitis, feco-oral transmission occur in viruses of Hep E,A The optic chlasma lesion causes Bitemporal hemianopia Diagnostic investigation of mystheBia Gravis is Anti ach antibodt test undergoing an axillary node clearance for breast cancer encountered during the axillary dissection? Cerebellum connected to midbrain via Sup. cerebral peduncles Chronic hpertension Edema is due to Increase hydrostatic pressure Buy our book 'GoldStandard FCPS'(All papers arranged chapterwise, unitwistopic wise, 1-liner) and revise 11yrs past papers in 7 days Order at 03129684658. Join FcpsWorld Online Classes and Clear exam in 1st Attempt (94% Passing ratio), www.fcpsworld.com Fetal period starts after		
Restrictive lung disease like Pulmonary fibrosis has normal A young farmer while working in field became unconscious . He will also have Join FcpsWorld Online Classes and Clear exam in 1st Attempt (94% Passing ratio). www.fcpsworld.com VC < 80% is Restrictive lung disease Posterior interventrivlr arter, is the branch of RGA Join FcpsWorld Online Classes and Clear exam in 1st Attempt (94% Passing ratio). www.fcpsworld.com Buy our book 'GoldStandard FCPS' (All papers arranged chapterwise, unitwise, topic wise, 1-liner) and revise 11yrs past papers in 7 days Order at 03129684658. Second part of duodenum is crossed anteriorly by Transverse mesocolon pain and dryness of eyes, dry mouth and parotid swelling, dysphagia and pneumonitis, feco-oral transmission occur in viruses of Hep E,A The optic chlasma lesion causes Bitemporal hemianopia Diagnostic investigation of mystheBia Gravis is undergoing an axillary node clearance for breast cancer encountered during the axillary dissection? Cerebellum connected to midbrain via Sup. cerebral peduncles Chronic hpertension Edema is due to Increase hydrostatic pressure Buy our book 'GoldStandard FCPS' (All papers arranged chapterwise, unitwise, topic wise, 1-liner) and revise 11yrs past papers in 7 days Order at 03129684658. Join FcpsWorld Online Classes and Clear exam in 1st Attempt (94% Passing ratio). www.fcpsworld.com Fetal period starts after	Buy our book 'GoldStandard FCPS'(All papers arranged chapterwise, unitwis	se,topic wise,1-liner) and
A young farmer while working in field became unconscious . He will also have Join FcpsWorld Online Classes and Clear exam in 1st Attempt (94% Passing ratio). www.fcpsworld.com VC < 80% is Restrictive lung disease Posterior interventrivlr arter, is the branch of RGA Join FcpsWorld Online Classes and Clear exam in 1st Attempt (94% Passing ratio). www.fcpsworld.com Buy our book 'GoldStandard FCPS' (All papers arranged chapterwise, unitwise, topic wise, 1-liner) and revise 11yrs past papers in 7 days Order at 03129684658. Second part of duodenum is crossed anteriorly by Transverse mesocolon pain and dryness of eyes, dry mouth and parotid swelling, dysphagia and pneumonitis, feco-oral transmission occur in viruses of The optic chlasma lesion causes Bitemporal hemianopia Diagnostic investigation of mystheBia Gravis is undergoing an axillary node clearance for breast cancer encountered during the axillary dissection? Cerebellum connected to midbrain via Chronic hpertension Edema is due to Increase hydrostatic pressure Buy our book 'GoldStandard FCPS' (All papers arranged chapterwise, unitwise, topic wise, 1-liner) and revise 11yrs past papers in 7 days Order at 03129684658. Join FcpsWorld Online Classes and Clear exam in 1st Attempt (94% Passing ratio). www.fcpsworld.com Fetal period starts after		
Ioin FcpsWorld Online Classes and Clear exam in 1st Attempt (94% Passing ratio). www.fcpsworld.com VC < 80% is Restrictive lung disease Posterior interventrivir arter, is the branch of RGA Join FcpsWorld Online Classes and Clear exam in 1st Attempt (94% Passing ratio). www.fcpsworld.com Buy our book 'GoldStandard FCPS' (All papers arranged chapterwise, unitwise, topic wise, 1-liner) and revise 11yrs past papers in 7 days Order at 03129684658. Second part of duodenum is crossed anteriorly by Transverse mesocolon pain and dryness of eyes, dry mouth and parotid swelling, dysphagia and pneumonitis, feco-oral transmission occur in viruses of The optic chlasma lesion causes Bitemporal hemianopia Diagnostic investigation of mystheBia Gravis is undergoing an axillary node clearance for breast cancer encountered during the axillary dissection? Cerebellum connected to midbrain via Chronic hpertension Edema is due to Increase hydrostatic pressure Buy our book 'GoldStandard FCPS'(All papers arranged chapterwise, unitwise, topic wise, 1-liner) and revise 11yrs past papers in 7 days Order at 03129684658. Join FcpsWorld Online Classes and Clear exam in 1st Attempt (94% Passing ratio). www.fcpsworld.com Fetal period starts after	Restrictive lung disease like Pulmonary fibrosis has normal	FEV1/FVC
Join FcpsWorld Online Classes and Clear exam in 1st Attempt (94% Passing ratio). www.fcpsworld.com VC < 80% is Restrictive lung disease Posterior interventrivlr arter, is the branch of RGA Join FcpsWorld Online Classes and Clear exam in 1st Attempt (94% Passing ratio). www.fcpsworld.com Buy our book 'GoldStandard FCPS'(All papers arranged chapterwise, unitwise,topic wise,1-liner) and revise 11yrs past papers in 7 days Order at 03129684658. Second part of duodenum is crossed anteriorly by Transverse mesocolon pain and dryness of eyes, dry mouth and parotid swelling, dysphagia and pneumonitis, feco-oral transmission occur in viruses of Hep E,A The optic chlasma lesion causes Bitemporal hemianopia Diagnostic investigation of mystheBia Gravis is Anti ach antibodt test undergoing an axillary node clearance for breast cancer encountered during the axillary dissection? Cerebellum connected to midbrain via Sup. cerebral peduncles Chronic hpertension Edema is due to Increase hydrostatic pressure Buy our book 'GoldStandard FCPS'(All papers arranged chapterwise, unitwise, topic wise,1-liner) and revise 11yrs past papers in 7 days Order at 03129684658. Join FcpsWorld Online Classes and Clear exam in 1st Attempt (94% Passing ratio), www.fcpsworld.com Fetal period starts after	A young farmer while working in field became unconscious . He will also	Bilateral pinpoint pupil
Posterior interventrivlr arter, is the branch of RGA Join FcpsWorld Online Classes and Clear examin_1st Attempt (94% Passing ratio). www.fcpsworld.com Buy our book 'GoldStandard FCPS'(All papers arranged chapterwise, unitwise,topic wise,1-liner) and revise 11yrs past papers in 7 days Order at 03129684658. Second part of duodenum is crossed anteriorly by Transverse mesocolon pain and dryness of eyes, dry mouth and parotid swelling, dysphagia and pneumonitis, feco-oral transmission occur in viruses of Hep E,A The optic chlasma lesion causes Bitemporal hemianopia Diagnostic investigation of mystheBia Gravis is Anti ach antibodt test undergoing an axillary node clearance for breast cancer encountered during the axillary dissection? Cerebellum connected to midbrain via Sup. cerebral peduncles Chronic hpertension Edema is due to Increase hydrostatic pressure Buy our book 'GoldStandard FCPS'(All papers arranged chapterwise, unitwise, topic wise,1-liner) and revise 11yrs past papers in 7 days Order at 03129684658. Join FcpsWorld Online Classes and Clear exam in 1st Attempt (94% Passing ratio), www.fcpsworld.com Fetal period starts after		
Posterior interventrivir arter, is the branch of Join FcpsWorld Online Classes and Clear exam in 1st Attempt (94% Passing ratio). www.fcpsworld.com Buy our book 'GoldStandard FCPS' (All papers arranged chapterwise, unitwise, topic wise, 1-liner) and revise 11yrs past papers in 7 days Order at 03129684658. Second part of duodenum is crossed anteriorly by Transverse mesocolon pain and dryness of eyes, dry mouth and parotid swelling, dysphagia and pneumonitis, feco-oral transmission occur in viruses of Hep E,A The optic chlasma lesion causes Bitemporal hemianopia Diagnostic investigation of mystheBia Gravis is undergoing an axillary node clearance for breast cancer encountered during the axillary dissection? Cerebellum connected to midbrain via Sup. cerebral peduncles Chronic hpertension Edema is due to Increase hydrostatic pressure Buy our book 'GoldStandard FCPS' (All papers arranged chapterwise, unitwise, topic wise, 1-liner) and revise 11yrs past papers in 7 days Order at 03129684658. Join FcpsWorld Online Classes and Clear exam in 1st Attempt (94% Passing ratio). www.fcpsworld.com Fetal period starts after		ratio). www.fcpsworld.com
Join FcpsWorld Online Classes and Clear exam in 1st Attempt (94% Passing ratio). www.fcpsworld.com Buy our book 'GoldStandard FCPS' (All papers arranged chapterwise, unitwise,topic wise,1-liner) and revise 11yrs past papers in 7 days Order at 03129684658. Second part of duodenum is crossed anteriorly by Transverse mesocolon pain and dryness of eyes, dry mouth and parotid swelling, dysphagia and pneumonitis, feco-oral transmission occur in viruses of Hep E,A The optic chlasma lesion causes Bitemporal hemianopia Diagnostic investigation of mystheBia Gravis is Anti ach antibodt test undergoing an axillary node clearance for breast cancer encountered during the axillary dissection? Cerebellum connected to midbrain via Sup. cerebral peduncles Chronic hpertension Edema is due to Increase hydrostatic pressure Buy our book 'GoldStandard FCPS'(All papers arranged chapterwise, unitwise,topic wise,1-liner) and revise 11yrs past papers in 7 days Order at 03129684658. Join FcpsWorld Online Classes and Clear exam in 1st Attempt (94% Passing ratio), www.fcpsworld.com Fetal period starts after	VC < 80% is	Restrictive lung disease
Buy our book 'GoldStandard FCPS' (All papers arranged chapterwise, unitwise,topic wise,1-liner) and revise 11yrs past papers in 7 days Order at 03129684658. Second part of duodenum is crossed anteriorly by Transverse mesocolon pain and dryness of eyes, dry mouth and parotid swelling, dysphagia and pneumonitis, feco-oral transmission occur in viruses of The optic chlasma lesion causes Bitemporal hemianopia Diagnostic investigation of mystheBia Gravis is undergoing an axillary node clearance for breast cancer encountered during the axillary dissection? Cerebellum connected to midbrain via Sup. cerebral peduncles Chronic hpertension Edema is due to Increase hydrostatic pressure Buy our book 'GoldStandard FCPS' (All papers arranged chapterwise, unitwise,topic wise,1-liner) and revise 11yrs past papers in 7 days Order at 03129684658. Join FcpsWorld Online Classes and Clear exam in 1st Attempt (94% Passing ratio). www.fcpsworld.com Fetal period starts after	Posterior interventrivir arter, is the branch of	RGA
Buy our book 'GoldStandard FCPS' (All papers arranged chapterwise, unitwise,topic wise,1-liner) and revise 11yrs past papers in 7 days Order at 03129684658. Second part of duodenum is crossed anteriorly by Transverse mesocolon pain and dryness of eyes, dry mouth and parotid swelling, dysphagia and pneumonitis, feco-oral transmission occur in viruses of The optic chlasma lesion causes Bitemporal hemianopia Diagnostic investigation of mystheBia Gravis is undergoing an axillary node clearance for breast cancer encountered during the axillary dissection? Cerebellum connected to midbrain via Sup. cerebral peduncles Chronic hpertension Edema is due to Increase hydrostatic pressure Buy our book 'GoldStandard FCPS' (All papers arranged chapterwise, unitwise,topic wise,1-liner) and revise 11yrs past papers in 7 days Order at 03129684658. Join FcpsWorld Online Classes and Clear exam in 1st Attempt (94% Passing ratio). www.fcpsworld.com Fetal period starts after		
revise 11yrs past papers in 7 days Order at 03129684658. Second part of duodenum is crossed anteriorly by Transverse mesocolon pain and dryness of eyes, dry mouth and parotid swelling, dysphagia and pneumonitis, feco-oral transmission occur in viruses of Hep E,A The optic chlasma lesion causes Bitemporal hemianopia Diagnostic investigation of mystheBia Gravis is Anti ach antibodt test undergoing an axillary node clearance for breast cancer encountered during the axillary dissection? Cerebellum connected to midbrain via Sup. cerebral peduncles Chronic hpertension Edema is due to Increase hydrostatic pressure Buy our book 'GoldStandard FCPS'(All papers arranged chapterwise, unitwise,topic wise,1-liner) and revise 11yrs past papers in 7 days Order at 03129684658. Join FcpsWorld Online Classes and Clear exam in 1st Attempt (94% Passing ratio). www.fcpsworld.com Fetal period starts after	Join FcpsWorld Online Classes and Clear exam in 1st Attempt (94% Passing	ratio). www.fcpsworld.com
revise 11yrs past papers in 7 days Order at 03129684658. Second part of duodenum is crossed anteriorly by Transverse mesocolon pain and dryness of eyes, dry mouth and parotid swelling, dysphagia and pneumonitis, feco-oral transmission occur in viruses of Hep E,A The optic chlasma lesion causes Bitemporal hemianopia Diagnostic investigation of mystheBia Gravis is Anti ach antibodt test undergoing an axillary node clearance for breast cancer encountered during the axillary dissection? Cerebellum connected to midbrain via Sup. cerebral peduncles Chronic hpertension Edema is due to Increase hydrostatic pressure Buy our book 'GoldStandard FCPS'(All papers arranged chapterwise, unitwise,topic wise,1-liner) and revise 11yrs past papers in 7 days Order at 03129684658. Join FcpsWorld Online Classes and Clear exam in 1st Attempt (94% Passing ratio). www.fcpsworld.com Fetal period starts after	Buy our book 'GoldStandard FCPS' (All papers arranged chapterwise, unitwis	se,topic wise,1-liner) and
pain and dryness of eyes, dry mouth and parotid swelling, dysphagia and pneumonitis, feco-oral transmission occur in viruses of Hep E,A The optic chlasma lesion causes Bitemporal hemianopia Diagnostic investigation of mystheBia Gravis is Anti ach antibodt test undergoing an axillary node clearance for breast cancer encountered during the axillary dissection? Cerebellum connected to midbrain via Sup. cerebral peduncles Chronic hpertension Edema is due to Increase hydrostatic pressure Buy our book 'GoldStandard FCPS'(All papers arranged chapterwise, unitwise,topic wise,1-liner) and revise 11yrs past papers in 7 days Order at 03129684658. Join FcpsWorld Online Classes and Clear exam in 1st Attempt (94% Passing ratio). www.fcpsworld.com Fetal period starts after		
feco-oral transmission occur in viruses of Hep E,A The optic chlasma lesion causes Bitemporal hemianopia Diagnostic investigation of mystheBia Gravis is Anti ach antibodt test undergoing an axillary node clearance for breast cancer encountered during the axillary dissection? Cerebellum connected to midbrain via Sup. cerebral peduncles Chronic hpertension Edema is due to Increase hydrostatic pressure Buy our book 'GoldStandard FCPS'(All papers arranged chapterwise, unitwise, topic wise, 1-liner) and revise 11yrs past papers in 7 days Order at 03129684658. Join FcpsWorld Online Classes and Clear exam in 1st Attempt (94% Passing ratio). www.fcpsworld.com Fetal period starts after 8 **https://doi.org/10.1001/10.	Second part of duodenum is crossed anteriorly by	Transverse mesocolon
feco-oral transmission occur in viruses of The optic chlasma lesion causes Bitemporal hemianopia Diagnostic investigation of mystheBia Gravis is Anti ach antibodt test undergoing an axillary node clearance for breast cancer encountered during the axillary dissection? Cerebellum connected to midbrain via Sup. cerebral peduncles Chronic hpertension Edema is due to Increase hydrostatic pressure Buy our book 'GoldStandard FCPS'(All papers arranged chapterwise, unitwise,topic wise,1-liner) and revise 11yrs past papers in 7 days Order at 03129684658. Join FcpsWorld Online Classes and Clear exam in 1st Attempt (94% Passing ratio). www.fcpsworld.com Fetal period starts after		sjogren syndrome
The optic chlasma lesion causes Diagnostic investigation of mystheBia Gravis is undergoing an axillary node clearance for breast cancer encountered during the axillary dissection? Cerebellum connected to midbrain via Chronic hpertension Edema is due to Buy our book 'GoldStandard FCPS' (All papers arranged chapterwise, unitwise, topic wise, 1-liner) and revise 11yrs past papers in 7 days Order at 03129684658. Join FcpsWorld Online Classes and Clear exam in 1st Attempt (94% Passing ratio). www.fcpsworld.com Fetal period starts after Bitemporal hemianopia Anti ach antibodt test Thoracodorsal trunk Sup. cerebral peduncles Increase hydrostatic pressure Pressure Buy our book 'GoldStandard FCPS' (All papers arranged chapterwise, unitwise, topic wise, 1-liner) and revise 11yrs past papers in 7 days Order at 03129684658. Join FcpsWorld Online Classes and Clear exam in 1st Attempt (94% Passing ratio). www.fcpsworld.com		Hep E,A
undergoing an axillary node clearance for breast cancer encountered during the axillary dissection? Cerebellum connected to midbrain via Chronic hpertension Edema is due to Buy our book 'GoldStandard FCPS' (All papers arranged chapterwise, unitwise, topic wise,1-liner) and revise 11yrs past papers in 7 days Order at 03129684658. Join FcpsWorld Online Classes and Clear exam in 1st Attempt (94% Passing ratio). www.fcpsworld.com Fetal period starts after Thoracodorsal trunk Thoracodorsal trunk Thoracodorsal trunk Thoracodorsal trunk Thoracodorsal trunk Sup. cerebral peduncles Increase hydrostatic pressure Pressure 8th week	The optic chlasma lesion causes	-
during the axillary dissection? Cerebellum connected to midbrain via Chronic hpertension Edema is due to Buy our book 'GoldStandard FCPS'(All papers arranged chapterwise, unitwise,topic wise,1-liner) and revise 11yrs past papers in 7 days Order at 03129684658. Join FcpsWorld Online Classes and Clear exam in 1st Attempt (94% Passing ratio). www.fcpsworld.com Fetal period starts after 8 th week	Diagnostic investigation of mystheBia Gravis is	Anti ach antibodt test
Chronic hpertension Edema is due to Buy our book 'GoldStandard FCPS' (All papers arranged chapterwise, unitwise, topic wise,1-liner) and revise 11yrs past papers in 7 days Order at 03129684658. Join FcpsWorld Online Classes and Clear exam in 1st Attempt (94% Passing ratio). www.fcpsworld.com Fetal period starts after Sup. cerebral peduncles Increase hydrostatic pressure pressure 8 sup. cerebral peduncles 1 ncrease hydrostatic pressure pressure 8 sup. cerebral peduncles 8 sup. cerebral peduncles	undergoing an axillary node clearance for breast cancer encountered	Thoracodorsal trunk
Chronic hpertension Edema is due to Buy our book 'GoldStandard FCPS' (All papers arranged chapterwise, unitwise, topic wise,1-liner) and revise 11yrs past papers in 7 days Order at 03129684658. Join FcpsWorld Online Classes and Clear exam in 1st Attempt (94% Passing ratio). www.fcpsworld.com Fetal period starts after 8 th week	during the axillary dissection?	
Buy our book 'GoldStandard FCPS'(All papers arranged chapterwise, unitwise,topic wise,1-liner) and revise 11yrs past papers in 7 days Order at 03129684658. Join FcpsWorld Online Classes and Clear exam in 1st Attempt (94% Passing ratio). www.fcpsworld.com Fetal period starts after 8 th week	Cerebellum connected to midbrain via	Sup. cerebral peduncles
Buy our book 'GoldStandard FCPS'(All papers arranged chapterwise, unitwise,topic wise,1-liner) and revise 11yrs past papers in 7 days Order at 03129684658. Join FcpsWorld Online Classes and Clear exam in 1st Attempt (94% Passing ratio). www.fcpsworld.com Fetal period starts after 8 th week	Chronic hpertension Edema is due to	Increase hydrostatic
revise 11yrs past papers in 7 days Order at 03129684658. Join FcpsWorld Online Classes and Clear exam in 1st Attempt (94% Passing ratio). www.fcpsworld.com Fetal period starts after 8 th week		pressure
Join FcpsWorld Online Classes and Clear exam in 1st Attempt (94% Passing ratio). www.fcpsworld.com Fetal period starts after 8 th week	Buy our book 'GoldStandard FCPS'(All papers arranged chapterwise, unitwis	se,topic wise,1-liner) and
Fetal period starts after 8 th week	revise 11yrs past papers in 7 days Order at 03129684658.	
	Join FcpsWorld Online Classes and Clear exam in 1st Attempt (94% Passing ratio). www.fcpsworld.com	
drug can be given preoperatively to a patient with liver decompression Lorazepam	Fetal period starts after	8 th week
	drug can be given preoperatively to a patient with liver decompression	Lorazepam



- ✓ Now you can join us Online for MD/MS & Fcps Preparation
- ✓ Complete course in 2months including Past paper discussion
- ✓ Join from anywhere using mobile/laptop using internet
- ✓ 100% feasible with job and 100% time adjustment for students
- ✓ www.fcpsworld.com or Contact 03129684658
- ✓ Hostel Facility is also available (for those who want to join physical classes)



www.facebook.com/FcpsWorld www.facebook.com/GynaeObsWorld www.facebook.com/Ophtworld www.t.me/fcps1byfcpsworld

is	
Villous surrounded by Cytotrophoblast and syncitiotroohoblast is	primary villous
A person goes to 4th floors by rapidly climbing stairs, on reaching his	Increased preload
cardiac output is increased by 50% due to	
Buy our book 'GoldStandard FCPS'(All papers arranged chapterwise, unitwi	se,topic wise,1-liner) and
revise 11yrs past papers in 7 days Order at 03129684658.	
Erythropoiesis does not occurs in	Kidney
Assessment of muscle injury is done by	Creatinine kinase
Buy our book 'GoldStandard FCPS'(All papers arranged chapterwise, unitwi	se,topic wise,1-liner) and
revise 11yrs past papers in 7 days Order at 03129684658.	
Common cause of fat necrosis is	Trauma
Join FcpsWorld Online Classes and Clear exam in 1st Attempt (94% Passing	
Buy our book 'GoldStandard FCPS'(All papers arranged chapterwise, unitwi	se,topic wise,1-liner) and
revise 11yrs past papers in 7 days Order at 03129684658.	
Increase in heart rate will decrease	Slow ventricular filling
	phase
Patient is on warfarin to counteract its effect use	Vltk+ffp
Thyroglossal duct cyst moves on swallowing because it is invested in	Pretracheal fascia
AFP is raised in	Embryonalcarcinoma
Kidney activates	Activates 25
FCPS WORLD	cholecalceferol to 1.25
	dihydrocholecalotferol
in formation of aschoff bodies earliest change	Fibrinoid necrosis
Join FcpsWorld Online Classes and Clear exam in 1st Attempt (94% Passing ratio). www.fcpsworld.com	
Buy our book 'GoldStandard FCPS'(All papers arranged chapterwise, unitwi	se,topic wise,1-liner) and
revise 11yrs past papers in 7 days Order at 03129684658.	
PT measures factors	2,5,7,10
microscopic feature of malignant tumor is	Invasion
loin pain, painful micturition. Urine shows pus cells. On investigation	urine culture
WBCs are 15000, next step is	
Positive Predictive value	Indicates true positives
	from all positives
During staging laparotomy of ovarian ca ovarian artery is ligated near	Ureter
pelvic brim result in damage of	



- ✓ Now you can join us Online for MD/MS & Fcps Preparation
- ✓ Complete course in 2months including Past paper discussion
- ✓ Join from anywhere using mobile/laptop using internet
- ✓ 100% feasible with job and 100% time adjustment for students
- ✓ www.fcpsworld.com or Contact 03129684658
- ✓ Hostel Facility is also available (for those who want to join physical classes)



www.facebook.com/FcpsWorld www.facebook.com/GynaeObsWorld www.facebook.com/Ophtworld www.t.me/fcps1byfcpsworld

Join FcpsWorld Online Classes and Clear exam in 1st Attempt (94% Passi	ng ratio). www.fcpsworld.com
Join FcpsWorld Online Classes and Clear exam in 1st Attempt (94% Passi	ng ratio). www.fcpsworld.com
Person taking carbohydrates in diet muet also take	Vit B1(thiamine)
absence mutation in P53 causes	apoptosis
A female with difficult labour and bleeding from multiple sites shows labs of inc PT, APTT, BT, Hb=4 g/dl, platelets=20x10	DIC
Diabetic patient with abscess on angle of mouth discharging sinus Histology shows granuloma, causative organism is	Actinomycetes
A patient is having tremors while doing the voluntary movement of hands and falls toward the Rt side lesion is in	Right cerebellar lesion
staining of cytokeratin will help to	Confirms a neoplasia to be carcinoma
RBC shape and membrane integrity is attributed to	Spectrin
Abdominal angina is due to occlusion of	superior Mesenteric artery
Join FcpsWorld Online Classes and Clear exam in 1st Attempt (94% Passi	ng ratio). www.fcpsworld.com
the venous blood returns to the heart by	muscle pump in calves
One bar body in nucleus is present in	Normal female
enlarged liver and hepatocytes filled with lipids, cause of death is	Chronic alcoholism
Buy our book 'GoldStandard FCPS' (All papers arranged chapterwise, unit revise 11yrs past papers in 7 days Order at 03129684658.	wise,topic wise,1-liner) and
Join FcpsWorld Online Classes and Clear exam in 1st Attempt (94% Passi	ng ratio). www.fcpsworld.com
Epicardium is a layer of	Serous pericardium
enlarged lymph node in tonsillitis is	Jugulodigestric
Anti voltage gated calcium channel antibodies are present in	Lambert Eaton Syndrome
A person at the end of the marathon race will have	High glucagon and low insulin
gene amplification in children causes	Neuroblastoma
Join FcpsWorld Online Classes and Clear exam in 1st Attempt (94% Passi	ng ratio). www.fcpsworld.com
Bile salts help in	Absorption of lipid
Join FcpsWorld Online Classes and Clear exam in 1st Attempt (94% Passi	ng ratio). www.fcpsworld.com
severe pancreatitis has raised level of	Lipase
severe pancreatitis has raised level of tracheal epithelium is	Lipase Pseudo stratified ciliated columnar epithelium



- ✓ Now you can join us Online for MD/MS & Fcps Preparation
- ✓ Complete course in 2months including Past paper discussion
- ✓ Join from anywhere using mobile/laptop using internet
- ✓ 100% feasible with job and 100% time adjustment for students
- ✓ www.fcpsworld.com or Contact 03129684658
- ✓ Hostel Facility is also available (for those who want to join physical classes)



www.facebook.com/FcpsWorld www.facebook.com/GynaeObsWorld www.facebook.com/Ophtworld www.t.me/fcps1byfcpsworld

Join FcpsWorld Online Classes and Clear exam in 1st Attempt (94% Passing	ratio). www.fcpsworld.com
A preganant female has Hb: 9.1 g/dl with normocytic normochromic	Plasma Volume
picture due to	Expansion
Pneumonia with thick yellow mucoid sputum. Cause	S. Aureus
Join FcpsWorld Online Classes and Clear exam in 1st Attempt (94% Passing	ratio). www.fcpsworld.com
Erythropoitin is always raised in	Secondary polycythemia
Pregnant lady presented with pallor and spoon Shape nails Labs will	Low MCV, MCHC & MCH
show	
Buy our book 'GoldStandard FCPS'(All papers arranged chapterwise, unitwis	se,topic wise,1-liner) and
revise 11yrs past papers in 7 days Order at 03129684658.	
Coronary sinus drain	2/3 blood
1st line anti tumor cell is	NK cells
primary active transport in cell ocurrs in	H-K pump in stomach
regarding sciatic nerve injury truth is that	Injury does not effect
	peroneus muscle
Buy our book 'GoldStandard FCPS'(All papers arranged chapterwise, unitwis	se,topic wise,1-liner) and
revise 11yrs past papers in 7 days Order at 03129684658.	
Join FcpsWorld Online Classes and Clear exam in 1st Attempt (94% Passing	ratio). www.fcpsworld.com
Grading of the carcinoma shows	Degree of diff. of cells
Join FcpsWorld Online Classes and Clear exam in 1st Attempt (94% Passing	
Plasma halflife of a drug depends upon	Rate of clearance
In a pituitary adenoma. The Bitemporal hamianopia occurs due to lesion	Central Part of Optic
of	chiasma
The main function of Human chorionic gonadotropin is to	Maintain pregnancy
Difference between crohnus disease and ulcerative collitis is of	Perianal lesions.
Join FcpsWorld Online Classes and Clear exam in 1st Attempt (94% Passing ratio). www.fcpsworld.com	
Buy our book 'GoldStandard FCPS'(All papers arranged chapterwise, unitwis	se,topic wise,1-liner) and
revise 11yrs past papers in 7 days Order at 03129684658.	
Anterior relationship of right kidney	Liver,.2nd part of
	duodenum,.Small
	intestine
Buy our book 'GoldStandard FCPS'(All papers arranged chapterwise, unitwis	se,topic wise,1-liner) and
revise 11yrs past papers in 7 days Order at 03129684658.	
Baroreceptors respond Maximally by decreased firing frequency in	rapidly decreasing BP



- ✓ Now you can join us Online for MD/MS & Fcps Preparation
- ✓ Complete course in 2months including Past paper discussion
- ✓ Join from anywhere using mobile/laptop using internet
- ✓ 100% feasible with job and 100% time adjustment for students
- ✓ www.fcpsworld.com or Contact 03129684658
- ✓ Hostel Facility is also available (for those who want to join physical classes)



www.facebook.com/FcpsWorld www.facebook.com/GynaeObsWorld www.facebook.com/Ophtworld www.t.me/fcps1byfcpsworld

A female with primary amenorrhea, webbed neck and short heigth has	Turner syndrome
Buy our book 'GoldStandard FCPS'(All papers arranged chapterwise, unitwis	se,topic wise,1-liner) and
revise 11yrs past papers in 7 days Order at 03129684658.	
inhibitory to growth hormone is	Somatostallin
Drug of choice for Clostridium difficile is	Metronidazole
Leg got thin when plaster of paris is removed due to	Disuse atrophy
Join FcpsWorld Online Classes and Clear exam in 1st Attempt (94% Passing	ratio). www.fcpsworld.com
drugs playing a beneficial role in subarachnoid hemorrhage is	Nimodipine
Good method to diffenentiate the tumor cells is	Cytochemistry
Absence mutation in P53 cause	Apoptosis
Join FcpsWorld Online Classes and Clear exam in 1st Attempt (94% Passing	ratio). www.fcpsworld.com
complete Ventricular depolarization (systole) in cardiac phase is shown	ST Segment
by	
Pain in auricle during chewing is due to involvement of	Auriculotemporal nerve
largeest cell in blood vessel is	Monocytes
Join FcpsWorld Online Classes and Clear exam in 1st Attempt (94% Passing	ratio). www.fcpsworld.com
injury to thoracodorsal nerve, cannot scratch back due to damage of	Latisimus dorsi
Most important role in thrombosis pathogenesis due to platelet	Endothelial injury
adhesion is of	
Second heart sound is heard during	Insovolumetric relaxation
Increased specific gravity of urine shows its	Concentration
A COPD patient has pH 7.52, pCO2 31, HCO3 22 has	Respiratory alkalosis
Two cousins bleed profusely after circumcision. test for dx	Activated partial
	thromboplastin time
H2 Blocker is	Cimetidine
Gastric Motility & Acid secretion is inhibited after Fatty meal by	Secretin
Purkinje Conducting pathway of heart is piasent in	Sub Endocardium
Long standing arthritis with a positive RA factor, osteophytes and	Rheumatoid Arthritis
crepitus and urate crystals is	
problem with breathing, pedal edema distended jugular pressure, basal	CCF
crepitations in lungs shifting dullness has.dx	
Neural crest deHMative is	Adrenal medulla



- ✓ Now you can join us Online for MD/MS & Fcps Preparation
- ✓ Complete course in 2months including Past paper discussion
- ✓ Join from anywhere using mobile/laptop using internet
- ✓ 100% feasible with job and 100% time adjustment for students
- ✓ www.fcpsworld.com or Contact 03129684658
- ✓ Hostel Facility is also available (for those who want to join physical classes)





www.facebook.com/FcpsWorld www.facebook.com/GynaeObsWorld www.facebook.com/Ophtworld www.t.me/fcps1byfcpsworld

A patient had arrhythmia and P waves were absent due to effect in	Atrial Systole
Buy our book 'GoldStandard FCPS'(All papers arranged chapterwise, unitwise,topic wise,1-liner) and	
revise 11yrs past papers in 7 days Order at 03129684658.	
Join FcpsWorld Online Classes and Clear exam in 1st Attempt (94% Passing	ratio). www.fcpsworld.com
Most abundant glial cells in gray matter	Protoplasmic astrocytes
Intervertbral joints have	Fibrocartilage
In CLD and portal htn haematemesis occurs from	Left gastric vein
Mantoux test skin induration after 24 hrs will be due to	Delayed T Cell mediated
isn't true regarding G6PD deficiency?	rarely affect male
Buy our book 'GoldStandard FCPS'(All papers arranged chapterwise, unitwi	se,topic wise,1-liner) and
revise 11yrs past papers in 7 days Order at 03129684658.	
Damage of Nerve arising from left side of dorsal brainstem causing	Trochlear nerve
diplopia and unable to read is	
Known carcinogen from esophageal carcinoma is	smoking
Invasion & Metastasis tumour is best described-by	staging
Buy our book 'GoldStandard FCPS'(All papers arranged chapterwise, unitwise, topic wise, 1-liner) and	
revise 11yrs past papers in 7 days Order at 03129684658.	
Patient with problem in maintaining her memory diarrhea with rashes	Vitamin B3
over the skin has deficiency of	
HLA gene located on	chromosome 6
Join FcpsWorld Online Classes and Clear exam in 1st Attempt (94% Passing ratio). www.fcpsworld.com	
Join FcpsWorld Online Classes and Clear exam in 1st Attempt (94% Passing ratio). www.fcpsworld.com	
central tendency is	mean
Vitamin D resistant Riokets is	Malabsorption syndrome
Apex of heart is supplied by	Marginal artery
Cellular vault is regulated by	Apoptosis /
In pregnancy Ovulation is inhibited by	Increase Prolactin
Center of REM is present in	pons
Normal filtration fraction is	20%
1	l



- ✓ Now you can join us Online for MD/MS & Fcps Preparation
- ✓ Complete course in 2months including Past paper discussion
- ✓ Join from anywhere using mobile/laptop using internet
- ✓ 100% feasible with job and 100% time adjustment for students
- ✓ www.fcpsworld.com or Contact 03129684658
- ✓ Hostel Facility is also available (for those who want to join physical classes)







FILE IS ONLY FOR CLASS STUDENTS (DO NOT SHARE)

Join FcpsWorld Telegram group

www.t.me/fcps1byfcpsworld

AND

Whatsapp 03129684658 to join whatsapp group of

your specialty





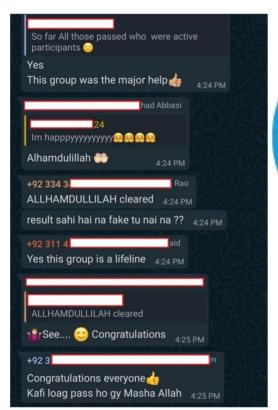

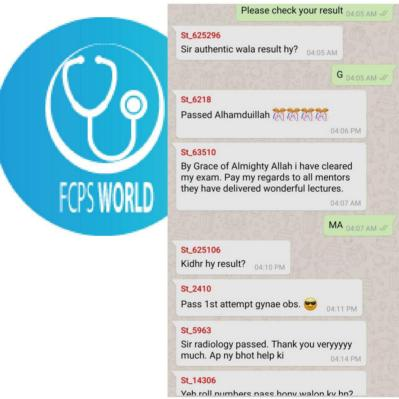

& Many More Success Stories



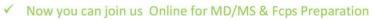

- Complete course in 2months including Past paper discussion
- ✓ Join from anywhere using mobile/laptop using internet
- ✓ 100% feasible with job and 100% time adjustment for students
- ✓ www.fcpsworld.com or Contact 03129684658
- ✓ Hostel Facility is also available (for those who want to join physical classes)

FILE IS ONLY FOR CLASS STUDENTS (DO NOT SHARE)





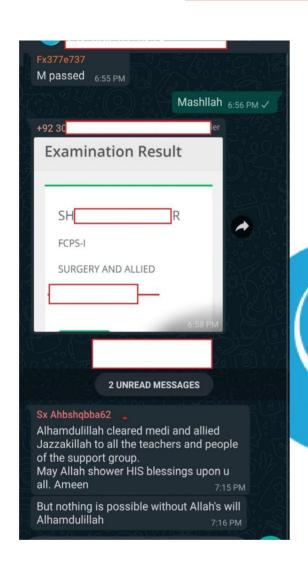

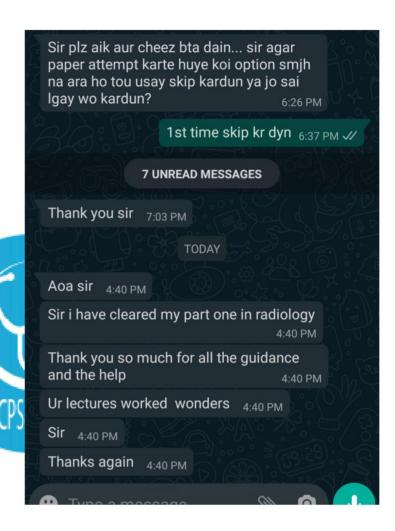

& Many More Success Stories



- Now you can join us Online for MD/MS & Fcps Preparation
- ✓ Complete course in 2months including Past paper discussion
- ✓ Join from anywhere using mobile/laptop using internet
- ✓ 100% feasible with job and 100% time adjustment for students
- √ www.fcpsworld.com or Contact 03129684658
- ✓ Hostel Facility is also available (for those who want to join physical classes)



www.facebook.com/FcpsWorld www.facebook.com/GynaeObsWorld www.facebook.com/Ophtworld www.t.me/fcps1byfcpsworld





- ✓ Now you can join us Online for MD/MS & Fcps Preparation
- ✓ Complete course in 2months including Past paper discussion
- Join from anywhere using mobile/laptop using internet
- ✓ 100% feasible with job and 100% time adjustment for students
- √ www.fcpsworld.com or Contact 03129684658
- ✓ Hostel Facility is also available (for those who want to join physical classes)









- ✓ Now you can join us Online for MD/MS & Fcps Preparation
- ✓ Complete course in 2months including Past paper discussion
- ✓ Join from anywhere using mobile/laptop using internet
- ✓ 100% feasible with job and 100% time adjustment for students
- √ www.fcpsworld.com or Contact 03129684658
- ✓ Hostel Facility is also available (for those who want to join physical classes)







FILE IS ONLY FOR CLASS STUDENTS (DO NOT SHARE)

GoldStandard FCPS

- √ Feb 2021 papers (recent updated)
- ✓ Authentic most repeated papers.
- ✓ MCQs with explanation and reference.
- √ 1 liner for rapid revision. (Cram them)
- ✓ Clear FCPS-1 in 1st Attempt (Dont miss chance)
- ✓ Free Cash on Delivery Order at 03129684658

FCPS WORLD



- Now you can join us Online for MD/MS & Fcps Preparation
- ✓ Complete course in 2months including Past paper discussion
- ✓ Join from anywhere using mobile/laptop using internet
- ✓ 100% feasible with job and 100% time adjustment for students
- √ www.fcpsworld.com or Contact 03129684658
- ✓ Hostel Facility is also available (for those who want to join physical classes)