

Www.Fcpsworld.com (Institute for Fcps & Md/Ms)

www.facebook.com/FcpsWorld
www.facebook.com/GynaeObsWorld
www.facebook.com/Ophtworld
www.t.me/fcps1byfcpsworld



www.FCPSWORLD.com

GoldStandard FCPS (FCPS-1)

Medicine & Allied

17-June-2021 (Evening)

Recent Past Papers

www.Fcpsworld.com

- ✓ Clear FCPS-1 in **FIRST ATTEMPT**
- ✓ Entire course will be completed in 2 months.
- ✓ Live lectures via video Portal
- ✓ Daily Test session (Test discussion will be on Via Portal)
- ✓ Follow our complete guideline for FCPS-1
- ✓ Get Hands on 20,000 CPSP question (most of them repeat)
- ✓ Free study material, [whatsapp](#) group (only for our students)
- ✓ Don't Miss the chance. (LIMITED SEATS AVAILABLE.)
- ✓ WWW.FCPSWORLD.com
- ✓ WWW.facebook.com/fcpsworld
- ✓ For Details Phone# 03129684658



- ✓ Now you can join us Online for MD/MS & Fcps Preparation
- ✓ Complete course in 2months including Past paper discussion
- ✓ Join from anywhere using mobile/laptop using internet
- ✓ 100% feasible with job and 100% time adjustment for students
- ✓ www.fcpsworld.com or Contact 03129684658
- ✓ Hostel Facility is also available (for those who want to join physical classes)

(Errors and omissions excepted)

Cram Statements Inshllah 40 % to 60% paper will come from this file. DO not skip any file

Keratin pearls structure is seen in	Squamous cell carcinoma
Abdominal surgery on the 10th postoperative day complained of onset of dyspnea chest pain and hemoptysis.dx	Pulmonary embolism
Buy our book 'GoldStandard FCPS'(All papers arranged chapterwise, unitwise,topic wise,1-liner) and revise 11yrs past papers in 7 days Order at 03129684658.	
Glucagon secretion is increased by	Exercise
early cirrhosis occurs in	HCV
The Adenohypophysis is derivative of	Rathkes pouch
Join FcpsWorld Online Classes and Clear exam in 1st Attempt (94% Passing ratio).	
Patient after Renal Transplant using Inwiuna-supressants presents with High grade fever, Neck rigidity and headaches. Cause is	Cryptococcus
Post op patient unable to protrude tongue due to damage of	Genioglossus
2nd heart sound is produced due to	Closure of aortic and pulmonary valves
A female with difficult labour 2 days back and bleeding from multiple sites. On labs: inc PT, APTT, BT, Hb=4.2 g/dl, platelets=10x10 cause is	DIC
For pregnant drug of choice in hypertension is ?	Methyldopa
Join FcpsWorld Online Classes and Clear exam in 1st Attempt (94% Passing ratio).	
left ventricular hypertrophy with early diastolic murmur.dx	Aortic Regurgitation
Buy our book 'GoldStandard FCPS'(All papers arranged chapterwise, unitwise,topic wise,1-liner) and revise 11yrs past papers in 7 days Order at 03129684658.	
A patient on ATT is having pain in big toe. Labs showed hyperuricemia. drug causing this pain is	Pyrazinamide
structures in the kidney responsible for sensing inadequate perfusion and secreting renin is	JG cells
botulism genes are	encoded by a bacteriophage.
Hering Breuer reflex is due to	Stretch receptors in bronchioles
COX 2 is blocked by	Meloxicam
History of MI 24 hrs back, patient collapsed suddenly due to	Cardiac arrhythmia
Buy our book 'GoldStandard FCPS'(All papers arranged chapterwise, unitwise,topic wise,1-liner) and revise 11yrs past papers in 7 days Order at 03129684658.	
Greenish, malodorous vaginal discharge. On microscopy, a metpear	Trichomonas



- ✓ Now you can join us Online for MD/MS & Fcps Preparation
- ✓ Complete course in 2months including Past paper discussion
- ✓ Join from anywhere using mobile/laptop using internet
- ✓ 100% feasible with job and 100% time adjustment for students
- ✓ www.fcpsworld.com or Contact 03129684658
- ✓ Hostel Facility is also available (for those who want to join physical classes)

shaped organism was identified. Dx is	
Resting tumors. Stooped posture, rigidity and shuffling gate are features of	Substantia nigra
Buy our book 'GoldStandard FCPS'(All papers arranged chapterwise, unitwise,topic wise,1-liner) and revise 11yrs past papers in 7 days Order at 03129684658.	
Join FcpsWorld Online Classes and Clear exam in 1st Attempt (94% Passing ratio).	
Plastic factory worker, exposed to hydrocarbons, is prone to have	Urinary bladder CA
A patient in supine position swallowed foreign body that would go to	Right apical segment of lower lobe
necrosis of omentum is	Fat necrosis
myalgias, pleural effusion, arthralgias without joint deformity for several years. screening test to diagnose	antinuclear antibody
Nerve arising from left side of dorsal brainHem is damage to cause diplopia and unable to read .nerve is	Trochlear nerve
Virulence of bacteria depends upon	Type of toxin
Aspirin prolongs bleeding time by inhibiting the synthesis of	Thromboxane A2 in platelets
Inactivated-toxin used as toxoid vaccine is of	Tetanus
Left gastric artery is a branch of	Celiac artery
Chronic alcoholic presents with malaise and significant weight loss, hepatitis has	HCC
Join FcpsWorld Online Classes and Clear exam in 1st Attempt (94% Passing ratio).	
Treatment of choice in CCF patient in emergency presented with LVF AND SOB is	I.V frusemide
Patient has petechiae on body. Labs show normal Hb and TLC but less platelets cause is	Idiopathic thrombocytopenicpurpura
Recurrent Epigastric pain not relieved by antacid.	Zollinger Ellison
respiratory centre has	Basic rhythm lies in dorsal medulla
Join FcpsWorld Online Classes and Clear exam in 1st Attempt (94% Passing ratio).	
structure get damaged while passing superficial to flexor retinaculum is	Ulnar artery and nerve
Cells that remained in G0 phase is	Skeletal muscle cells
commonest site for lumbar puncture is	L4-L5
Buy our book 'GoldStandard FCPS'(All papers arranged chapterwise, unitwise,topic wise,1-liner) and revise 11yrs past papers in 7 days Order at 03129684658.	



- ✓ Now you can join us Online for MD/MS & Fcps Preparation
- ✓ Complete course in 2months including Past paper discussion
- ✓ Join from anywhere using mobile/laptop using internet
- ✓ 100% feasible with job and 100% time adjustment for students
- ✓ www.fcpsworld.com or Contact 03129684658
- ✓ Hostel Facility is also available (for those who want to join physical classes)

Two liters normal saline infusion will result in	Decreased urine osmolarity
A lymphoid structure that received lymphatics in the subcapsular sinus is	Lymph node
Aschoff Bodies in Rheumatic heart diseasedoesnt show	Epitheloid cells
His aortic and carotid bodies are activated through	Low O2 & high CO2
Join FcpsWorld Online Classes and Clear exam in 1st Attempt (94% Passing ratio).	
Buy our book 'GoldStandard FCPS'(All papers arranged chapterwise, unitwise,topic wise,1-liner) and revise 11yrs past papers in 7 days Order at 03129684658.	
Neural crest derivative ?	Adrenal medulla
In irreversible cell injury important event is	Massive Ca ²⁺ influx
In Nephrotic syndrom when proteinuria is >3.5gm, generalized oedema is due to	Dec. oncotic pressure
Night sweats. discharging sinus on neck. No growth on culture. Initial step investigation is	ZN staining
Mast cell beneath epithelium will	Releases histamine and heparin
patient blood pressure is 150/95. His serum-Renin level is higher than normal.the stimulus for this increased level of renin is	Increased sympathetic stimulation via Renal nerves
Join FcpsWorld Online Classes and Clear exam in 1st Attempt (94% Passing ratio).	
Transitional epithelium of bladder is derived from	Endoderm+mesoderm
Metastasis of malignancy is because of	Down-regulation of E-cadherin
Dietary precursor of serotonin is	Tryptophan
The chronic anemia cause cardiovascular system to	Inc. Cardiac Output
Nerve for taste sweet of Anterior 2/3 of tongue is	facial nerve
Join FcpsWorld Online Classes and Clear exam in 1st Attempt (94% Passing ratio).	
Patient with BP70/60 mm of Hg, Pulse = 120 bpm.initial management is	Volume replacement
Buy our book 'GoldStandard FCPS'(All papers arranged chapterwise, unitwise,topic wise,1-liner) and revise 11yrs past papers in 7 days Order at 03129684658.	
A 35 yr male Patient had Mfosternal pain Biopsy from showed Columnar epit	Barret's esophagus
block or damage thoracic duct results in	Chylopericardium
Contraction that occurs repeatedly without any pause is	Tetanzation
in Duchene muscular dystrophy defected protein is	Dystrophin 3
Buy our book 'GoldStandard FCPS'(All papers arranged chapterwise, unitwise,topic wise,1-liner) and	



- ✓ Now you can join us Online for MD/MS & Fcps Preparation
- ✓ Complete course in 2months including Past paper discussion
- ✓ Join from anywhere using mobile/laptop using internet
- ✓ 100% feasible with job and 100% time adjustment for students
- ✓ www.fcpsworld.com or Contact 03129684658
- ✓ Hostel Facility is also available (for those who want to join physical classes)

revise 11yrs past papers in 7 days Order at 03129684658.	
A women is having cold intolerance with weight gain,test needed to be done is	TSH
Join FcpsWorld Online Classes and Clear exam in 1st Attempt (94% Passing ratio).	
structure at the level of highest point of iliac crest:	Body of L4
Buy our book 'GoldStandard FCPS'(All papers arranged chapterwise, unitwise,topic wise,1-liner) and revise 11yrs past papers in 7 days Order at 03129684658.	
UMNL has muscle weakness and	inc. tone
DOC in diabetic gastroparesis to increase the tone of lower esophageal Sphincter & increase gastric emptying is	Metoclopramide
Unloading of oxygen in tissues	decreases with increased ph
Red man syndrome is caused by	vancomycin
Pregnant lady having crush Long Bone fractures Dies after 3 days due to	Fat embolism
baby vaccinated now has rash fever, decreased platelet. peripheral smear shows large platelets. Dx	ITP
Join FcpsWorld Online Classes and Clear exam in 1st Attempt (94% Passing ratio).	
A pregnant patient pre- eclampsia and Hx of Fits bp 190/110, best medicine to bring down the blood pressure	Hydralazine
Join FcpsWorld Online Classes and Clear exam in 1st Attempt (94% Passing ratio).	
Buy our book 'GoldStandard FCPS'(All papers arranged chapterwise, unitwise,topic wise,1-liner) and revise 11yrs past papers in 7 days Order at 03129684658.	
Join FcpsWorld Online Classes and Clear exam in 1st Attempt (94% Passing ratio).	
Neural crest derivative is	Sensory spinal ganglia
Join FcpsWorld Online Classes and Clear exam in 1st Attempt (94% Passing ratio).	
Histology slide shows rete ridges with nuclear atypia and nuclear pleomorphism with infiltrating malignant epithelial cells.Likely cause is	Verrucous Carcinoma
Join FcpsWorld Online Classes and Clear exam in 1st Attempt (94% Passing ratio).	
Aldosterone release is increased and resultantly increase in sodium levels by	Hyperkalemia
A Pt presented with RT side Hemiparesis, Hemi anesthesia and Left sided tongue deviation due to	Anterior spinal artery
artery most commonly perforated in posterior duodenal ulcer is	Posterior gastro-duodenal
Buy our book 'GoldStandard FCPS'(All papers arranged chapterwise, unitwise,topic wise,1-liner) and	



- ✓ Now you can join us Online for MD/MS & Fcps Preparation
- ✓ Complete course in 2months including Past paper discussion
- ✓ Join from anywhere using mobile/laptop using internet
- ✓ 100% feasible with job and 100% time adjustment for students
- ✓ www.fcpsworld.com or Contact 03129684658
- ✓ Hostel Facility is also available (for those who want to join physical classes)

revise 11yrs past papers in 7 days Order at 03129684658.	
Hyper extension injury to neck will cause	LMN lesion of Upper limb
Cushing triad cause is	Raise ICR, HTN, Bradycardia
Patient is taking K sparing diuretics and beta blockers. ECG will show	Tall T wave
best measure of Renal functions regarding transplant is	Serum creatinine
45X0 is karyotype of	Turner syndrome
GFR is dec due to	Decreased renal perfusion
Anterior pituitary gland develops from?	Ectoderm
Actin is bound to Z line by	Actinin
Intramembranous Subendothelial electron dense deposits are most characteristic of	Hepatitis B antigenemia
high amount of protein is present in	HDL
Buy our book 'GoldStandard FCPS'(All papers arranged chapterwise, unitwise,topic wise,1-liner) and revise 11yrs past papers in 7 days Order at 03129684658.	
During hanging damage structure is	Odontoid process of Axis
When supinator muscle is damaged, still some act of supination is possible due to	Biceps brachii
The most common cause of infarction in viscera is	Atheroma
Renal functioning in ESRD is checked by	Creatinine clearance
Lead poisoning is associated with RBC morphology of	Basophilic stippling
In anesthetized patient heat will not produce due to	Loss of muscle tone
Join FcpsWorld Online Classes and Clear exam in 1st Attempt (94% Passing ratio).	
Feature of auto immune disease is	Hematologic
Buy our book 'GoldStandard FCPS'(All papers arranged chapterwise, unitwise,topic wise,1-liner) and revise 11yrs past papers in 7 days Order at 03129684658.	
BCG vaccine is related to immunity through	Delayed Helper T Cells
A patient presented with BP 75/40 Cardiac output is two liters has	Hypovolemic shock
Buy our book 'GoldStandard FCPS'(All papers arranged chapterwise, unitwise,topic wise,1-liner) and revise 11yrs past papers in 7 days Order at 03129684658.	
1 st response after Vessel or Tissue injury is	Vasoconstriction
diagnosis of asthma in 20 yr. old male is	FEV1/FVC less than 65%
Fibrinogen is converted to Fibrin with release of	Fibrinopeptide A
In CLD and portal htn haematemesis occurs from	Left gastric vein
Nowrial Pulmonary artery wedge pressure is	6-12 mmHg
The rectal examination showed no ganglion cells. condition is	Hirshprung disease



- ✓ Now you can join us Online for MD/MS & Fcps Preparation
- ✓ Complete course in 2months including Past paper discussion
- ✓ Join from anywhere using mobile/laptop using internet
- ✓ 100% feasible with job and 100% time adjustment for students
- ✓ www.fcpsworld.com or Contact 03129684658
- ✓ Hostel Facility is also available (for those who want to join physical classes)

produces fluorescent pigments and resistant to antibiotic & antiseptics is	pseudomonas
A high white cell count in an acute viral infection, is marked by an increased number of	Lymphocytes
Diabetic patient presents with cough productive of thick mucoid jelly like sputum has	Klebsiella
inherited-defect of thrombosis include	factor V leiden
increase extracellular K (moves K out of the cell) occurs due to	PH
Buy our book 'GoldStandard FCPS'(All papers arranged chapterwise, unitwise,topic wise,1-liner) and revise 11yrs past papers in 7 days Order at 03129684658.	
Join FcpsWorld Online Classes and Clear exam in 1st Attempt (94% Passing ratio).	
Liver sinusoid	contain kupfer cells
Buy our book 'GoldStandard FCPS'(All papers arranged chapterwise, unitwise,topic wise,1-liner) and revise 11yrs past papers in 7 days Order at 03129684658.	
Gardeners spraying insecticides becomes unconscious with increase salivation should be given	Atropine
Patient with twin delivery complicated by post partum haemorrhage unable to breast feed due to	Sheehan syndrome
Buy our book 'GoldStandard FCPS'(All papers arranged chapterwise, unitwise,topic wise,1-liner) and revise 11yrs past papers in 7 days Order at 03129684658.	
Join FcpsWorld Online Classes and Clear exam in 1st Attempt (94% Passing ratio).	
Aspirin poisoning immediate treat is	Bicarbonate iv
Join FcpsWorld Online Classes and Clear exam in 1st Attempt (94% Passing ratio).	
3 layers of smooth muscles are present in	Fundus of stomach
2nd heart sound is produced due to	Closure of aortic and pulmonary valves
Join FcpsWorld Online Classes and Clear exam in 1st Attempt (94% Passing ratio).	
Tumor with nerve sheath involvement is	carcinoma ex-pleomorphic adenoma
Buy our book 'GoldStandard FCPS'(All papers arranged chapterwise, unitwise,topic wise,1-liner) and revise 11yrs past papers in 7 days Order at 03129684658.	
A febrile patient with ringing in the ear deep and rapid breathing vomiting, epigastric pain. ABGs showing PCo2 : 25, PO2 : 50, Ph :7.40, HC03 :11. Suffers from	Aspirin toxicity
submucosal fibrosis?	Pre malignant
Increase In Light Chain Immunoglobulins Is the characteristic feature	Systemic type Amyloidosis



- ✓ Now you can join us Online for MD/MS & Fcps Preparation
- ✓ Complete course in 2months including Past paper discussion
- ✓ Join from anywhere using mobile/laptop using internet
- ✓ 100% feasible with job and 100% time adjustment for students
- ✓ www.fcpsworld.com or Contact 03129684658
- ✓ Hostel Facility is also available (for those who want to join physical classes)

of	
Antioxident vitamin is	Vit E
Buy our book 'GoldStandard FCPS'(All papers arranged chapterwise, unitwise,topic wise,1-liner) and revise 11yrs past papers in 7 days Order at 03129684658.	
Diabetic with jaw draining abscess.Histological shows	Granuloma With abscee
Buy our book 'GoldStandard FCPS'(All papers arranged chapterwise, unitwise,topic wise,1-liner) and revise 11yrs past papers in 7 days Order at 03129684658.	
drug of choice for severe thyrotoxicosis in pregnant lady is	Propylthiouracil
Bilateral destruction of auditory cortex leads to	Total deafness
A patient has severe Vomiting for 1 day. Hyponatremia , Hypokalemia , Hypochloremia and Normal bicarb levels. Dx	Metabolic Alkalosis
Buy our book 'GoldStandard FCPS'(All papers arranged chapterwise, unitwise,topic wise,1-liner) and revise 11yrs past papers in 7 days Order at 03129684658.	
A CCF patient in emergency presented with LVF treatment of choice is	I.V frusemide
Pain abdomen and watery darrhea and projectile vomiting organism Is:	staph aureus
Buy our book 'GoldStandard FCPS'(All papers arranged chapterwise, unitwise,topic wise,1-liner) and revise 11yrs past papers in 7 days Order at 03129684658.	
Join FcpsWorld Online Classes and Clear exam in 1st Attempt (94% Passing ratio).	
Girl from poor family presented with frontal | bossing,leg bowing.pectus excavatum has deficiency of	vit D
The Damage to peroneus longus will result in	Loss of eversion
Join FcpsWorld Online Classes and Clear exam in 1st Attempt (94% Passing ratio).	
Buy our book 'GoldStandard FCPS'(All papers arranged chapterwise, unitwise,topic wise,1-liner) and revise 11yrs past papers in 7 days Order at 03129684658.	
Patient had dry cough, fever, hilar lymphadenopathy on CXR. microscopic finding is	Granuloma with asteroid bodies
A patient has Facial deviation along withloss of sensations on anterior 2/3 of tongue. The lesion lies is of	facial canal
Buy our book 'GoldStandard FCPS'(All papers arranged chapterwise, unitwise,topic wise,1-liner) and revise 11yrs past papers in 7 days Order at 03129684658.	
Buy our book 'GoldStandard FCPS'(All papers arranged chapterwise, unitwise,topic wise,1-liner) and revise 11yrs past papers in 7 days Order at 03129684658.	
True about amyloidosis	Stain with congo red



- ✓ Now you can join us Online for MD/MS & Fcps Preparation
- ✓ Complete course in 2months including Past paper discussion
- ✓ Join from anywhere using mobile/laptop using internet
- ✓ 100% feasible with job and 100% time adjustment for students
- ✓ www.fcpsworld.com or Contact 03129684658
- ✓ Hostel Facility is also available (for those who want to join physical classes)

Patient having Na 150 meq/ 1, K 3 meq/1, pH 7.5 has raised	Aldosterone
Buy our book 'GoldStandard FCPS'(All papers arranged chapterwise, unitwise,topic wise,1-liner) and revise 11yrs past papers in 7 days Order at 03129684658.	
Tachyphylaxis occurs due to	Rapid decrease in drug action
Most common cause of physiological hypoxemia is	V/Q mismatch
Axoneme of cilia has microtubules of	20
Active thyroid in blood is ?	T3
Major function of aldosterone is	Na & Water reabsorption increases in CCT
Parasitic infection raises	Eosinophils
High dose of opioid	depress the vomiting center properly
Join FcpsWorld Online Classes and Clear exam in 1st Attempt (94% Passing ratio).	
Fc portion of igG binds	C3b
A pregnant lady has mitral stenosis. To prevent atrial fibrillation she should be given	Iv heparin
Increase in Gluconeogenesis is by the?	cortisol
Join FcpsWorld Online Classes and Clear exam in 1st Attempt (94% Passing ratio).	
Split S2 is due to	Late closure of pulmonary valve
In a newborn maximum are immunoglobulins (Ig)	IgF
Treatment of cryptococcus neoformans meningitis is	Amphotericin B
Metastasis of malignancy is because of	Down-regulation of E-cadherin
Inactivated toxin is used as toxoid vaccine in	Tetanus
Buy our book 'GoldStandard FCPS'(All papers arranged chapterwise, unitwise,topic wise,1-liner) and revise 11yrs past papers in 7 days Order at 03129684658.	
In hypertrophic cardiomyopathy there is	Myocytes disarray
In pheochromocytoma preoperative control of blood pressure is done by	Alpha plus beta blockers
Regarding neutrophils correct statement is	More phagocytic in blood stream
Textile factory workers are prone to have	Byssinosis
Laterally Rotated thumb with reduced grip is due to damage of	median nerve
MI visible in lead 4 must have a damaged	LAD



- ✓ Now you can join us Online for MD/MS & Fcps Preparation
- ✓ Complete course in 2months including Past paper discussion
- ✓ Join from anywhere using mobile/laptop using internet
- ✓ 100% feasible with job and 100% time adjustment for students
- ✓ www.fcpsworld.com or Contact 03129684658
- ✓ Hostel Facility is also available (for those who want to join physical classes)

A man presented with stroke and effected ACA has damage to	Primary motor area
Patient on TPN has increased chance of developing	Hyperglycemia
Most aggressive carcinoma is	Melanoma
Drug contraindicated in CLD is	Pentazosin
Join FcpsWorld Online Classes and Clear exam in 1st Attempt (94% Passing ratio).	
Reticular fibers are present in	Tonsils
Child with 60% weight loss, not responding to vocal stimulus & bruises on leg shows	physical abuse
antacid that slow gastric emptying is	Aluminium hydroxide
Thyroid is	Enclosed in pretracheal fascia
Buy our book 'GoldStandard FCPS'(All papers arranged chapterwise, unitwise,topic wise,1-liner) and revise 11yrs past papers in 7 days Order at 03129684658.	
Lateral to trachea is	Reccent Laryngeal Nerve
A farmer working in feild on hot sunny day faints due to	Excess sweating
mother ask about illness but the psychiatrist refuses to tell anything	Confidentiality
Total water content in a body is	2/3rd
Intravascular damage 1st activated factor is	12
A pt with loss of gag reflex has	Vagus nerve injury
O-ve blood group dont agglutinate due to characteristic	No A & B Antigen
amyloidosis patient heart on autopsy was weighed 540oms due to	Hypertrophy
In horizontal rotation of neck. Muscles involved are	Both sternocleidomastoid
CSF absorption occurs through	Arachnoid Villi
Patient with dysphagia, severe chest pain, difficult belching and air fluid level has	Achalasia
Join FcpsWorld Online Classes and Clear exam in 1st Attempt (94% Passing ratio).	
Clasp knife rigidity is seen as	Exaggerated muscle activity
chest pain and ECG shows ST elevation In V1,2,3,4 has	Anteroseptal MI
Patient presents with Chorea and Athetosis, Lesion occurs in	Basal ganglia
Erythropoitin is always raised in	Secondary poly&ythemia
sign in liver of alcoholic man is	Disorganized liver architecture
joint pain in Deep sea divers due to	Arterial embolism
Bell's Phenomenon is	Eye globe moves upward



- ✓ Now you can join us Online for MD/MS & Fcps Preparation
- ✓ Complete course in 2months including Past paper discussion
- ✓ Join from anywhere using mobile/laptop using internet
- ✓ 100% feasible with job and 100% time adjustment for students
- ✓ www.fcpsworld.com or Contact 03129684658
- ✓ Hostel Facility is also available (for those who want to join physical classes)

	when he tries to close his eyes
Aortic insufficiency is found in	Ankyloses spondylitis
scar that extends beyond the wound margins	Keloid
Join FcpsWorld Online Classes and Clear exam in 1st Attempt (94% Passing ratio).	
A Pt suffered anterior wall MI due to embolus in his coronary artery will have	Coagulative necrosis
Join FcpsWorld Online Classes and Clear exam in 1st Attempt (94% Passing ratio).	
SCC secreted hormone leading to Cushingoid appearance is	ACTH
DOC in diabetic gastroparesis to increase the tone of lower esophageal Sphincter & increase gastric emptying is	Metoclopramide.
pericytes are found in	Small blood vessels
Organophosphorus poisoning characteristic feature is	pinpoint pupil
18th day after last menstrual bleeding, endometrial phase is	Secretory phase
Buy our book 'GoldStandard FCPS'(All papers arranged chapterwise, unitwise,topic wise,1-liner) and revise 11yrs past papers in 7 days Order at 03129684658.	
To assess strength of association between height and weight appropriate statistical test	T test
Grading of the carcinoma shows	Degree of Diff. of cells
Anticoagulant decreased in pregnancy is	AT3
Hyper extension injury to neck will cause	LMN lesion of Upper limb
Buy our book 'GoldStandard FCPS'(All papers arranged chapterwise, unitwise,topic wise,1-liner) and revise 11yrs past papers in 7 days Order at 03129684658.	
Prenatal diagnosis of thalassemia can be done via	Chorionic villous sampling
Absent thymus & Decreased cells in para cortex are seen in	Digeorge syndrome
Bradykinin is formed by	Action of kallikrein
A patient with signs of hyperthyroidism with raised T3 & T4 has	Primary hyperthyroidism
Commonest site for Lumbar puncture is	L4-L5
6 years old with sore throat and fever with hemolysis on sheep blood agar. Most likely diagnosis is of	Group A beta hemolytic streptococcus
Nasopharyngeal CA detected by the polymerase chain reaction (PCR) is caused by	EBV
Exchange through lungs depends upon	Partial pressure difference, Surface area
Buy our book 'GoldStandard FCPS'(All papers arranged chapterwise, unitwise,topic wise,1-liner) and	



- ✓ Now you can join us Online for MD/MS & Fcps Preparation
- ✓ Complete course in 2 months including Past paper discussion
- ✓ Join from anywhere using mobile/laptop using internet
- ✓ 100% feasible with job and 100% time adjustment for students
- ✓ www.fcpsworld.com or Contact 03129684658
- ✓ Hostel Facility is also available (for those who want to join physical classes)

revise 11yrs past papers in 7 days Order at 03129684658.	
Join FcpsWorld Online Classes and Clear exam in 1st Attempt (94% Passing ratio).	
Cough reflex is caused by	Vagus
Most effective in preventing DVT is	Low dose of LMWH
Buy our book 'GoldStandard FCPS'(All papers arranged chapterwise, unitwise,topic wise,1-liner) and revise 11yrs past papers in 7 days Order at 03129684658.	
Largest cell in blood vessel is	Monocytes
shock involves degranulation of basophils and mast cells is	Anaphylactic shock
Join FcpsWorld Online Classes and Clear exam in 1st Attempt (94% Passing ratio).	
squamous muscle cell Ca. cause of Lung cancer	Radon
Stroncium-90 in contamination of milk will cause	Osteosarcoma
Tumor maker raised in neutral tube defect is	AFP
Wbc<2000 and > 15000 is diagnostic of	Sepsis
Buy our book 'GoldStandard FCPS'(All papers arranged chapterwise, unitwise,topic wise,1-liner) and revise 11yrs past papers in 7 days Order at 03129684658.	
death in rheumatic fever occurs due too	Myocarditis
PaO2 is decreased in	V/Q mismatch
The Receptors for IgE are located on	Mast Cells+Basophils
Transient attachment of WBC to endothelium occurs by	Integrin
Join FcpsWorld Online Classes and Clear exam in 1st Attempt (94% Passing ratio).	
Cell Outline and Boundaries preserved in	Coagulative necrosis
shifts the O2-Hb dissociation curve to left	decrease in temperature

[Join FcpsWorld Telegram group](#)



- ✓ Now you can join us Online for MD/MS & Fcps Preparation
- ✓ Complete course in 2months including Past paper discussion
- ✓ Join from anywhere using mobile/laptop using internet
- ✓ 100% feasible with job and 100% time adjustment for students
- ✓ www.fcpsworld.com or Contact 03129684658
- ✓ Hostel Facility is also available (for those who want to join physical classes)

Www.Fcpsworld.com (Institute for Fcps & Md/Ms)

www.facebook.com/FcpsWorld

www.facebook.com/GynaeObsWorld

www.facebook.com/Ophtworld

www.t.me/fcps1byfcpsworld



www.t.me/fcps1byfcpsworld

AND

❖ **Whatsapp 03129684658 to join whatsapp group of your specialty**



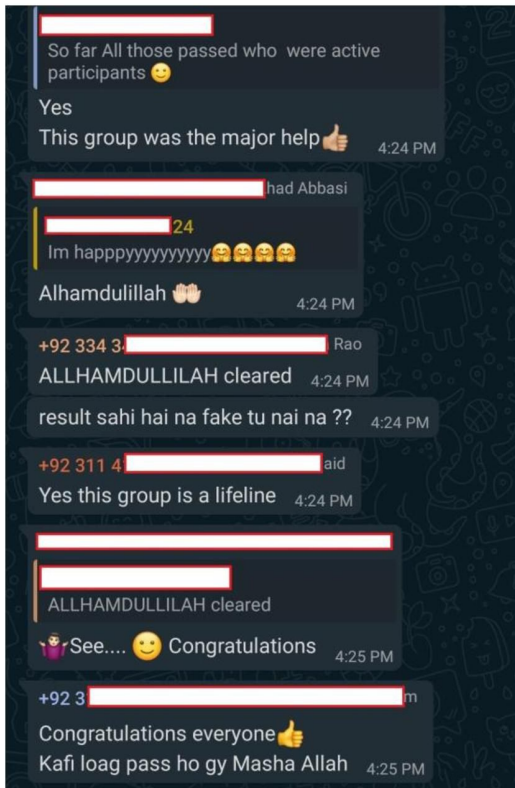

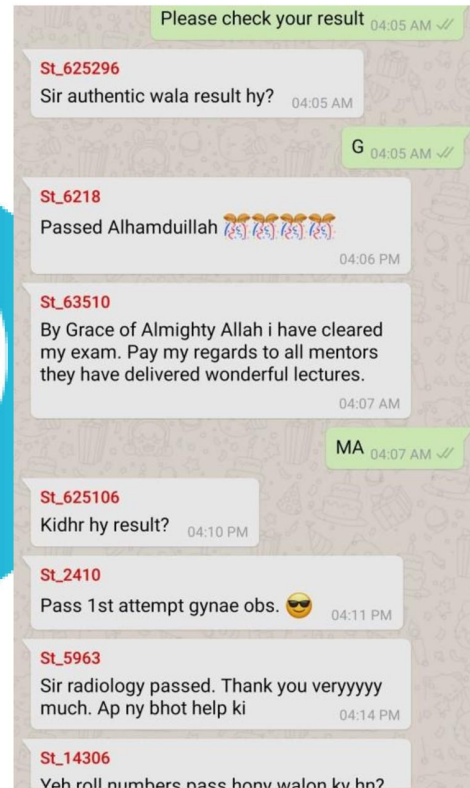

- ✓ Now you can join us Online for MD/MS & Fcps Preparation
- ✓ Complete course in 2months including Past paper discussion
- ✓ Join from anywhere using mobile/laptop using internet
- ✓ 100% feasible with job and 100% time adjustment for students
- ✓ www.fcpsworld.com or Contact 03129684658
- ✓ Hostel Facility is also available (for those who want to join physical classes)



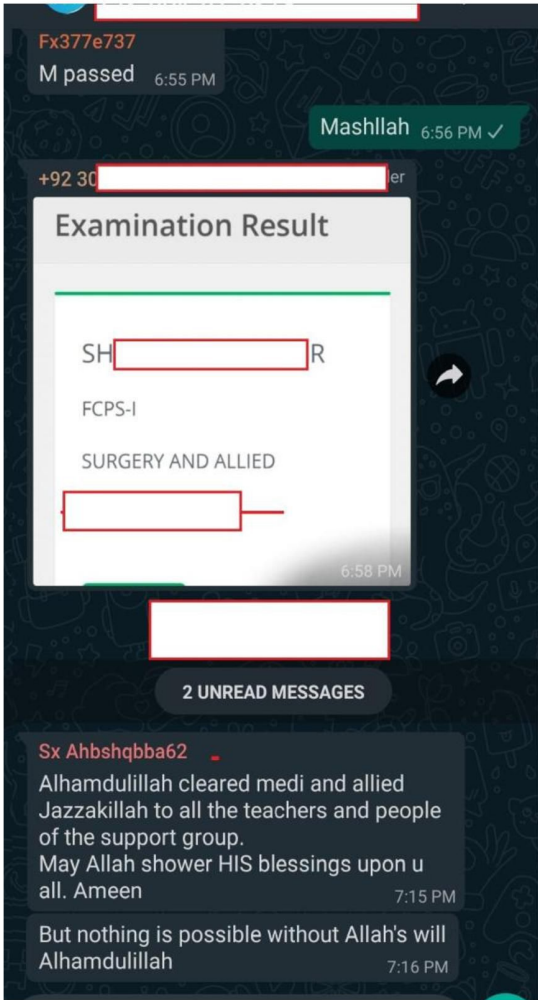

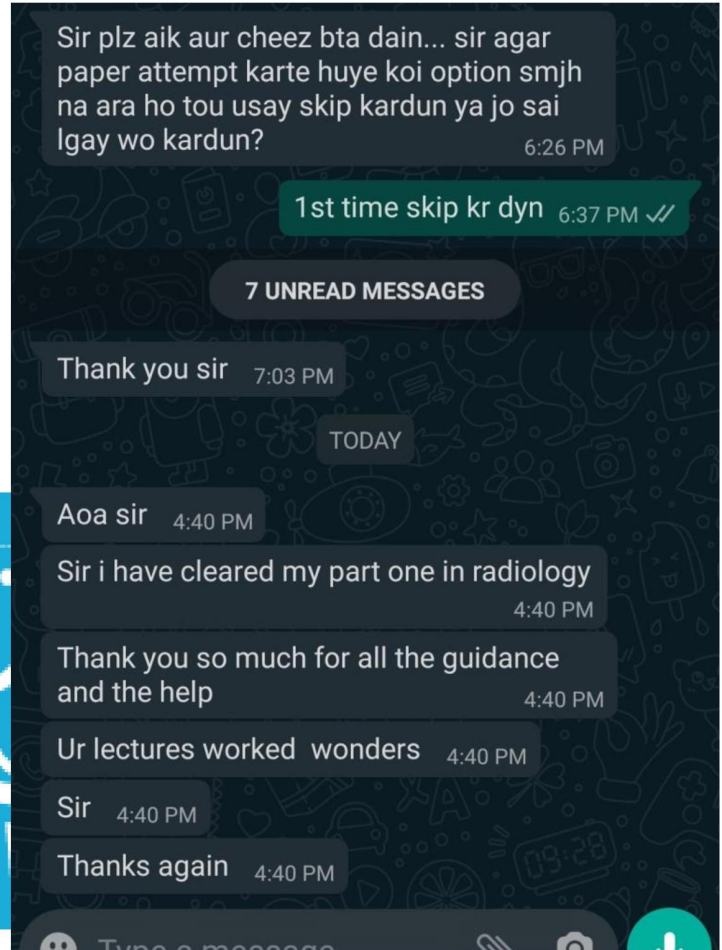

& Many More Success Stories



- ✓ Now you can join us Online for MD/MS & Fcps Preparation
- ✓ Complete course in 2months including Past paper discussion
- ✓ Join from anywhere using mobile/laptop using internet
- ✓ 100% feasible with job and 100% time adjustment for students
- ✓ www.fcpsworld.com or Contact 03129684658
- ✓ Hostel Facility is also available (for those who want to join physical classes)

Www.Fcpsworld.com (Institute for Fcps & Md/Ms)

www.facebook.com/FcpsWorld

www.facebook.com/GynaeObsWorld

www.facebook.com/Ophtworld

www.t.me/fcps1byfcpsworld



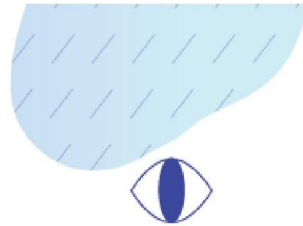

FCPS-1 ONLINE COURSE

Join FcpsWorld Online preparation courses and clear exam in 1st Attempt.

WWW.FCPSWORLD.COM



Fcpsworld



www.fcpsworld.com



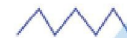

- ✓ Now you can join us Online for MD/MS & Fcps Preparation
- ✓ Complete course in 2months including Past paper discussion
- ✓ Join from anywhere using mobile/laptop using internet
- ✓ 100% feasible with job and 100% time adjustment for students
- ✓ www.fcpsworld.com or Contact 03129684658
- ✓ Hostel Facility is also available (for those who want to join physical classes)

Www.Fcpsworld.com (Institute for Fcps & Md/Ms)

www.facebook.com/FcpsWorld

www.facebook.com/GynaeObsWorld

www.facebook.com/Ophtworld

www.t.me/fcps1byfcpsworld



GoldStandard FCPS



- ✓ Now you can join us Online for MD/MS & Fcps Preparation
- ✓ Complete course in 2months including Past paper discussion
- ✓ Join from anywhere using mobile/laptop using internet
- ✓ 100% feasible with job and 100% time adjustment for students
- ✓ www.fcpsworld.com or Contact 03129684658
- ✓ Hostel Facility is also available (for those who want to join physical classes)



Www.Fcpsworld.com (Institute for Fcps & Md/Ms)

www.facebook.com/FcpsWorld

www.facebook.com/GynaeObsWorld

www.facebook.com/Ophtworld

www.t.me/fcps1byfcpsworld

- ✓ **Feb 2021 papers (recent updated)**
- ✓ **Authentic most repeated papers.**
- ✓ **MCQs with explanation and reference.**
- ✓ **1 liner for rapid revision. (Cram them)**
- ✓ **Clear FCPS-1 in 1st Attempt (Dont miss chance)**
- ✓ **Free Cash on Delivery Order at 03129684658**



- ✓ Now you can join us Online for MD/MS & Fcps Preparation
- ✓ Complete course in 2months including Past paper discussion
- ✓ Join from anywhere using mobile/laptop using internet
- ✓ 100% feasible with job and 100% time adjustment for students
- ✓ www.fcpsworld.com or Contact 03129684658
- ✓ Hostel Facility is also available (for those who want to join physical classes)